

NIH RELAIS Document Delivery

NIH-10096748

NIH -- W1 J0588

PAMELA GEHRON ROBEY
CSDB/NIDR/NIH Bldng 30 Rm 228
30 CONVENT DRIVE MSC 4320
BETHESDA, MD 20892

ATTN:	SUBMITTED:	2001-12-21 15:19:24
PHONE: 301-496-4563	PRINTED:	2001-12-27 08:45:53
FAX: 301-402-0824	REQUEST NO.:	NIH-10096748
E-MAIL:	SENT VIA:	LOAN DOC 5363377

NIH	Fiche to Paper	Journal
TITLE:	JOURNAL OF CLINICAL ENDOCRINOLOGY AND METABOLISM	
PUBLISHER/PLACE:	Endocrine Society Bethesda Md	
VOLUME/ISSUE/PAGES:	1994 Mar;78(3):803-6	803-6
DATE:	1994	
AUTHOR OF ARTICLE:	Malchoff CD; Reardon G; MacGillivray DC; Yamase H; Rogol AD;	
TITLE OF ARTICLE:	An unusual presentation of McCune-Albright syndrom	
ISSN:	0021-972X	
OTHER NOS/LETTERS:	Library reports holding volume or year 0375362 8126161	
SOURCE:	PubMed	
CALL NUMBER:	W1 J0588	
REQUESTER INFO:	AB424	
DELIVERY:	E-mail: probey@DIR.NIDCR.NIH.GOV	
REPLY:	Mail:	

NOTICE: THIS MATERIAL MAY BE PROTECTED BY COPYRIGHT LAW (TITLE 17, U.S. CODE)

-----National-Institutes-of-Health,-Bethesda,-MD-----

An Unusual Presentation of McCune-Albright Syndrome Confirmed by an Activating Mutation of the G_s α -Subunit from a Bone Lesion*

CARL D. MALCHOFF, GEORGE REARDON, DOUGALD C. MACGILLIVRAY,
HAROLD YAMASE, ALAN D. ROGOL, AND DIANA M. MALCHOFF

Departments of Surgery, Medicine, and Pathology and the Surgical Research Center, University of Connecticut Health Center (D.M., H.Y., C.D.M., D.M.M.), Farmington, Connecticut 06030-1110; St. Francis Hospital and Medical Center (G.R.), Hartford, Connecticut 06105; and the University of Virginia Health Sciences Center (A.D.R.), Charlottesville, Virginia 22901

ABSTRACT

The McCune-Albright syndrome (MAS) is characterized clinically by polyostotic fibrous dysplasia, café-au-lait skin lesions, sexual precocity, and various other endocrinopathies. Recent investigations suggest an etiological role for embryonic somatic missense mutations that predict the substitution of a His or Cys for Arg at amino acid 201 of the G_s α -subunit ($G_{s\alpha}$). Identification of these mutations in affected tissues is a sensitive assay that may help define a more complete clinical spectrum of the MAS. We investigated a woman who developed fibrous dysplasia 24 yr after premature menstruation. To determine if this was an unusual MAS variant, DNA and RNA were analyzed from affected and unaffected tissues.

From samples of affected rib and normal rib DNA was extracted, amplified by polymerase chain reaction, subcloned, and sequenced. RNA was extracted from affected bone, reverse transcribed, amplified by polymerase chain reaction, subcloned, and sequenced. DNA sequence predicting a His for Arg substitution at $G_{s\alpha}$ amino acid 201 was found in 47% of the recombinant plasmids from DNA of affected bone and 17% of the plasmids from DNA of unaffected bone; a significant ($P < 0.05$) difference in frequency. The His²⁰¹ substitution was found in 42% of the recombinant plasmids from RNA of affected bone. We conclude that this clinical variant is qualitatively indistinguishable from presentations of the complete MAS. (*J Clin Endocrinol Metab* 78: 803-806, 1994)

THE MCCUNE-ALBRIGHT syndrome (MAS) is an uncommon clinical disorder characterized by café-au-lait skin lesions, polyostotic fibrous dysplasia, sexual precocity, and other endocrinopathies (1-5). These protean manifestations are probably caused by embryonic somatic mutations leading to the substitution of His or Cys for Arg at amino acid 201 of the α -subunit of the signal transduction protein G_s ($G_{s\alpha}$) (6, 7). This mutation inhibits the GTPase activity of $G_{s\alpha}$, and adenylate cyclase is constitutively activated. The clinical characteristics are postulated to be caused by autonomous signaling in tissues, such as endocrine organs, which express $G_{s\alpha}$ -linked signaling mechanisms. Identification of $G_{s\alpha}$ mutations may help to define a more complete clinical spectrum of the MAS.

In this study we investigate the $G_{s\alpha}$ sequence in normal bone and the lesion of fibrous dysplasia in a subject with a potential variant of the MAS. Fibrous dysplasia developed 25 yr after transient premature menstruation and sexual precocity.

Received July 15, 1993. Accepted November 18, 1993.

Address all correspondence and requests for reprints to: Carl D. Malchoff, M.D., Ph.D., Surgical Research Center, University of Connecticut Health Center, 263 Farmington Avenue, Farmington, Connecticut 06030-1110.

* This work was supported in part by the Department of Surgery and the General Clinical Research Center of the University of Connecticut Health Center (Farmington, CT); the Endocrine Research and Education Fund, St. Francis Hospital and Medical Center (Hartford, CT); and a grant (to D.M.M.) from the American Cancer Society.

Case Report

A 27-yr-old woman developed fibrous dysplasia 24 yr after transient premature menstruation and sexual precocity. She had presented at age 3 yr with vaginal bleeding. Breast development was noted at age 4 yr, and a second episode of vaginal bleeding was observed at age 5 7/12 yr. She had no café-au-lait skin lesions, and two sets of radiographs of the chest, pelvis, skull, and long bones were normal. She was treated for 24 months with medroxyprogesterone acetate, and precocity resolved. She progressed normally through puberty, starting at age 10 yr, and had normal menses, starting at age 12 yr. At age 25 yr, she delivered a normal daughter. A chest x-ray at age 27 yr after minor trauma identified a single lesion of fibrous dysplasia. Her height was 165 cm, weight was 86 kg, blood pressure was 120/80 mm Hg, and pulse was 78 bpm. No café-au-lait skin lesions were found. The visual fields were full to confrontation, and the thyroid gland was of normal size without nodules. Radiographs of the ribs and long bones showed a single diffuse expansile lesion in the left seventh rib. Serum concentrations of electrolytes, including phosphate and calcium, were normal. Circulating concentrations of T_4 , T_3 , TSH, cortisol, ACTH, PRL, GH, and insulin-like growth factor-I were normal.

Materials and Methods

The subjects gave informed consent for this study, which was approved by the Institutional Review Board of the University of Connecticut Health Center.

Hormone assays

Serum cortisol concentration was measured by high pressure liquid chromatography (8). Plasma ACTH and serum TSH concentrations were measured by immunoradiometric assay at Nichols Institute (San Juan Capistrano, CA). Other serum hormone concentrations were determined by RIA.

DNA and RNA extraction

DNA was extracted from frozen pulverized bone and from mononuclear leukocytes (MNL) by the method of Gross-Bellard *et al.* (9). MNL were prepared by density gradient centrifugation with Ficoll-Hypaque (10). RNA was extracted from frozen pulverized bone using the guanidinium isothiocyanate method (11).

DNA amplification, subcloning, and sequencing

Figure 1 shows the strategy for amplifying, subcloning, and sequencing the regions of interest of the G_{α} gene (Fig. 1A) and G_{α} cDNA (Fig. 1B), and Table 1 shows the primers. Polymerase chain reaction (PCR)

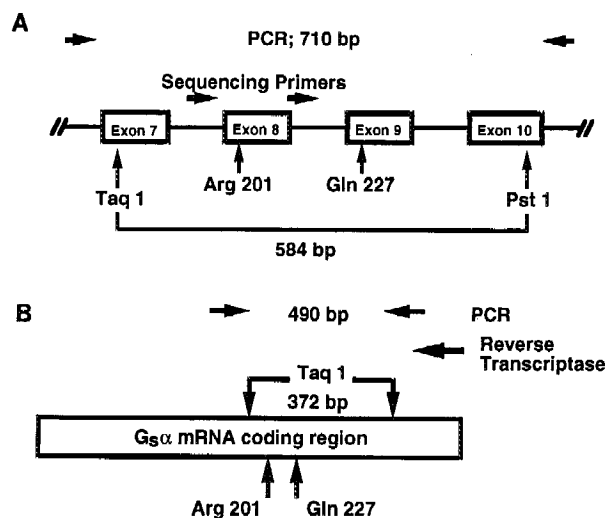

FIG. 1. Strategy for amplifying and subcloning selected regions of the G_{α} gene (A) and G_{α} cDNA (B). The approximate positions of Arg²⁰¹ and Gln²²⁷ within the gene and cDNA are indicated. The primers for sequencing, PCR amplification, and reverse transcription of RNA are indicated by the horizontal arrows, and the sequences of these primers are given in Table 1. The restriction enzyme sites used for subcloning are shown.

primers 1 and 2 were described by Lyons *et al.* (12). The numbering of G_{α} cDNA nucleotides and amino acids is according to Kozasa *et al.* (13). All PCR reactions were carried out with 12.5 pmol of each primer in a final volume of 100 μ L containing 50 mmol/L KCl, 10 mmol/L Tris (pH 8.3), 1.5 mmol/L $MgCl_2$, 0.01% gelatin, 200 μ mol/L deoxy-NTPs, and 2.5 U *Taq* polymerase (14).

Amplification of DNA from bone (PCR primers 1 and 2) yielded a 710-basepair (bp) fragment that was cleaved with *TaqI* and *PstI* and subcloned into Bluescript (Stratagene, La Jolla, CA). The mRNA from affected bone was reverse transcribed into cDNA. Total RNA (5 μ g) was incubated for 60 min at 37 C with 2.5 μ g reverse transcriptase primer in 50 μ L buffer containing 50 mmol/L Tris (pH 8.3), 75 mmol/L KCl, 3 mmol/L $MgCl_2$, 10 mmol/L dithiothreitol, 500 μ mol/L deoxy-NTPs, and 250 U Moloney murine leukemia virus reverse transcriptase (Bethesda Research Laboratories, Gaithersburg, MD). The region of interest was PCR amplified from 4 μ L of the reverse transcriptase mixture using PCR primers 4 and 5, cleaved with *TaqI*, and subcloned into Bluescript. Recombinant plasmids were sequenced by the dideoxy method (15).

Statistical significance was determined by χ^2 analysis.

Restriction enzyme assay

The A for G substitution in the G_{α} gene predicts a new *Nla3* restriction enzyme site. DNA (150 ng) from the indicated sources was PCR amplified by PCR primers 1 and 3, yielding a 354-bp product. The PCR-amplified DNA was precipitated with ammonium acetate and divided into two equal aliquots. One aliquot of each sample was cut with 5 U *Nla3* (New England Biolabs, Boston, MA) according to the conditions of the manufacturer in a final volume of 25 μ L for 13 h at 37 C, and the second aliquot was incubated without enzyme. Eight microliters of each reaction mixture were analyzed on a 6% polyacrylamide gel, followed by staining with ethidium bromide.

Results

Pathological examination of the two fragments of rib revealed that one was normal (Fig. 2A), whereas the other demonstrated the changes of fibrous dysplasia (Fig. 2B).

DNA was obtained from bone of a normal control, from the subject's unaffected and affected rib, and from mononuclear leukocytes of the subject. After PCR amplification

TABLE 1. Primers for amplification and sequencing G_{α} genomic DNA and cDNA

PCR primers		
GCGCTGTGAACACCCACGTGTCT	5'-Primer for G_{α} DNA amplification (located in the intron preceding exon 7)	PCR primer 1
CGCAGGGGGTGGGCGGTCACTCCA	3'-Primer for G_{α} DNA amplification (located in the intron following exon 10)	PCR primer 2
GAATGTCAAGAAACCTTGATCTCTGTT	3'-Primer for amplifying G_{α} DNA for restriction enzyme analysis	PCR primer 3
TGCTACGAACGCTCCAACGAGTACC	5'-Primer for G_{α} cDNA amplification (nucleotides 484-508)	PCR primer 4
TAGCATCCTCAGGAGTAGTGTAGCG	3'-Primer for G_{α} cDNA amplification (antisense to nucleotides 973-949)	PCR primer 5
Reverse transcriptase primer		
CATCTCGAATGAAGTACTTGGCCCGGGT-CACGCGT	Reverse transcriptase primer for G_{α} cDNA (antisense to nucleotides 1030-996)	Reverse transcription primer
Sequencing primers		
ACTACTCCAGACCTTTGC	Sequencing primer for G_{α} Arg ²⁰¹ position in amplified DNA	Sequencing primer 1
CAGTAAGCCAACTGTTACC	Sequencing primer for G_{α} Gln ²²⁷ position in amplified DNA	Sequencing primer 2

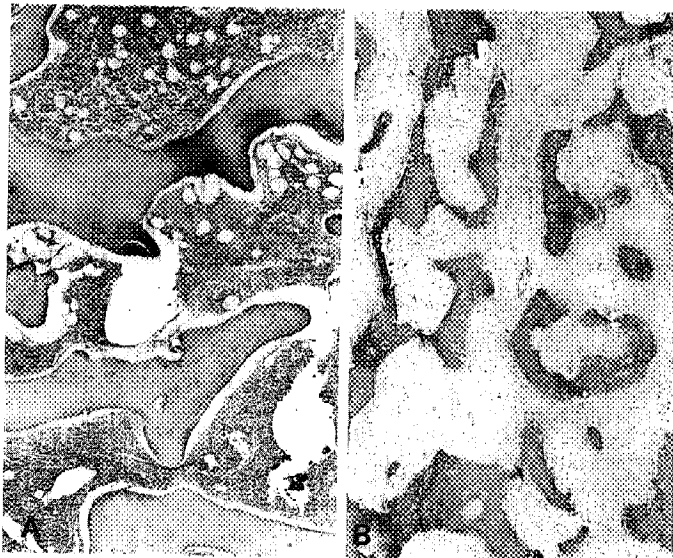

FIG. 2. Hematoxylin- and eosin-stained sections (original magnification, $\times 40$) of bone from normal rib (A) and the affected area showing fibrous dysplasia (B). The affected area shows smaller, poorly oriented trabeculae, and the marrow cells have been replaced by tightly packed, spindle-shaped cells. Under polarized light and reticulin stain (not shown), the affected bone appeared woven rather than lamellar. The intertrabecular spaces consisted of benign cellular fibrous stroma.

FIG. 3. Wild-type and mutant sequences of G_{α} . The regions of interest of G_{α} were amplified from DNA extracted from bone of a normal control, from the subject's affected and unaffected ribs, and from mRNA extracted from the subject's affected rib. These fragments were subcloned and sequenced, as described in *Materials and Methods*. The frequency of the mutant sequence was 47% in DNA amplified from affected bone and 17% in DNA amplified from unaffected bone ($P < 0.05$). Only the wild-type sequence was found in the DNA extracted from bone of a normal control. The mutant sequence was found in 42% of the recombinant clones prepared by amplifying cDNA complementary to mRNA of affected bone.

(PCR primers 1 and 2), a major band of 710 bp was identified, subcloned, and sequenced. Figure 3 shows examples of the two different sequences obtained for the codon of G_{α} amino acid 201. The mutant DNA sequence predicts a His for Arg substitution. The A for G substitution at cDNA nucleotide position 602 was found in greater frequency in DNA from affected bone than in DNA from unaffected bone of the subject. Of the recombinant plasmids obtained from PCR-amplified DNA of the subject's affected and unaffected bone, the mutant sequence was found in 9 of 19 (47%) and 3 of 18 (17%), respectively ($P < 0.05$). Of the recombinant plasmids obtained from DNA of a normal control, 0 of 10 demonstrated the mutant sequence. To determine whether

the mutant G_{α} is expressed in affected bone, we analyzed RNA from affected bone. Six of 13 (42%) of the recombinant clones had the mutant sequence. Not shown is the normal codon for glutamine at position 227 seen in all recombinant plasmids from all samples.

The PCR-amplified G_{α} DNA from the subject's MNL, affected bone, and unaffected bone was analyzed by restriction enzyme analysis. The 246-bp band created by the *Nla3* restriction enzyme cut is darkest in the PCR-amplified DNA of affected bone and absent in the PCR-amplified DNA from mononuclear leukocytes (Fig. 4). This suggests that the frequency of the mutation is greatest in DNA from affected bone, intermediate in the DNA from unaffected bone, and least in the MNL DNA. This semiquantitative estimate is consistent with the relative frequencies of the individual recombinant clone sequences.

Discussion

We tested the hypothesis that this clinical variant of the MAS is caused by an activating mutation of G_{α} . The clinical presentation was unusual for the MAS. The subject presented with vaginal bleeding at age 3 yr, but without bone lesions. Although other patients with the incomplete form of MAS (sexual precocity and bone lesions without skin lesions) have been described, the presentation of sexual precocity alone is quite unusual (2, 16, 17). The subject developed normally through spontaneous puberty, suggesting that the sexual precocity was not sustained. A single lesion of fibrous dysplasia was discovered 24 yr after the first episode of menstrual bleeding, and no other characteristics of MAS were present. Usually, the lesions of fibrous dysplasia are an early finding in MAS, although they have been reported to develop 9 yr after other manifestations (3, 4). Therefore, this is an unusual presentation for MAS.

We have determined that a bone lesion of fibrous dysplasia

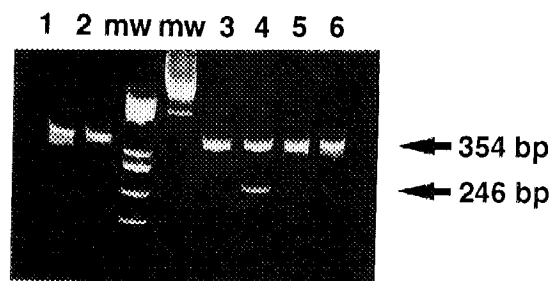

FIG. 4. Restriction enzyme analysis of amplified DNA from the subject's lymphocytes, affected bone, and unaffected bone. Lanes 1 and 2, Amplified MNL DNA. Lanes 3 and 4, Amplified DNA from affected bone. Lanes 5 and 6, Amplified DNA from unaffected bone. Lanes 2, 4, and 6, Amplified DNA cut with *Nla3*. Mol wt markers are in lanes marked mw. DNA (150 ng) from the indicated sources of the subject was amplified, as described in *Materials and Methods*, using PCR primers 1 and 3. The amplified DNA (354 bp) was precipitated with ammonium acetate, an aliquot was cut with *Nla3*, and the DNA was analyzed on a 6% polyacrylamide gel electrophoresis minigel with ethidium bromide staining, as described in *Materials and Methods*. Amplified DNA from MNL did not yield a visible 246-bp fragment when cut with *Nla3* (lane 2). Amplified DNA from affected and unaffected bone was partially cleaved by *Nla3* to yield a 246-bp fragment (lanes 4 and 6). The 246-bp fragment generated from amplified DNA of affected bone (lane 4) stained more intensely than that of unaffected bone (lane 6).

in this subject contains the His for Arg substitution at G_{α} position 201. The His²⁰¹ substitution has been reported in nonosseous affected tissues of other patients with MAS (6, 7). Therefore, a different mutation of the DNA cannot explain the unusual clinical presentation. It seems more likely that the mutation can occur at different stages of embryonic development, resulting in different degrees of mosaicism and, subsequently, different degrees of clinical involvement. The initial studies by Weinstein and colleagues (6) did not analyze DNA from bone. We were successful because we had access to freshly frozen bone. We found the normally occurring Gln at position 227. Mutations of Gln²²⁷ can also activate G_{α} . Such mutations have been proposed to cause endocrine overactivity in specific tissues (12, 18), but have not yet been observed in MAS (19). We also investigated whether the message for the mutant G_{α} was expressed in the bone lesions. Our results suggest that it is expressed at a frequency similar to the frequency found in bone DNA. As the message for the mutant G_{α} is present in bone, it seems likely that the mutant G_{α} protein is also expressed in this tissue. The relatively high frequency of the mutant message in the osseous lesion from this subject is in contrast to the absence of mutant message in skin lesions from other subjects (7). The expression of the mutant message has not yet been reported in other tissues.

The frequency of the mutant DNA sequence was greater in affected bone than in unaffected bone. The greater frequency of the mutant sequence in affected bone may be the result of random distribution, and/or it may reflect proliferative advantage of the cells carrying the mutant sequence. Unaffected bone may be a source of DNA for establishing the diagnosis in other patients.

Although we have studied a single affected tissue from a single subject with MAS, these results are sufficiently compelling to help define the clinical characteristics of this syndrome. First, the same activating mutation of G_{α} is associated with widely variant clinical syndromes. Second, the DNA mutation of the bone lesions is qualitatively identical to that found in other affected tissues of other patients with MAS (6). Third, the mutant G_{α} is expressed in bone lesions. Fourth, a simple restriction enzyme assay can be applied to screen for the presence of the His²⁰¹ substitution in affected and unaffected tissues. Fifth, unaffected bone is a source of mutant G_{α} DNA and may be useful in establishing the diagnosis of MAS.

In summary, we have analyzed the sequence of G_{α} at amino acid positions 201 and 227 in the affected and unaffected bone and lymphocytes of a subject with an unusual presentation of MAS. We conclude that the G_{α} with the His²⁰¹ substitution, which is probably responsible for the more classic presentations of the syndrome, is expressed and

probably responsible for the unusual clinical manifestations in our subject.

Acknowledgments

We wish to thank Drs. Edward Diekhoff and Douglas Bullington for their excellent clinical assistance in evaluating this subject, Dr. Lawrence Raisz for his helpful comments, and Mr. Brendan Walsh for his excellent technical assistance.

References

1. Albright F, Butler A, Hampton A, Smith P. 1937 Syndrome characterized by osteitis fibrosa disseminata, areas of pigmentation and endocrine dysfunction, with precocious puberty in females. *N Engl J Med*. 216:727-746.
2. Lee PA, van Dop C, Migeon CJ. 1986 McCune-Albright syndrome: long-term follow-up. *JAMA*. 256:2980-2984.
3. McCune D, Bruch H. 1937 Osteodystrophia fibrosa. Report of a case in which the condition was combined with precocious puberty, pathologic pigmentation of the skin, and hyperthyroidism, with a review of the literature. *Am J Dis Child*. 54:806-848.
4. Mauras N, Blizzard R. 1986 The McCune-Albright syndrome. *Acta Endocrinol (Copenh)*. 279(Suppl):207-217.
5. Benedict PH. 1962 Endocrine features in Albright's syndrome (fibrous dysplasia of bone). *Metabolism*. 11:30-45.
6. Weinstein L, Shenker A, Gejman P, Merino M, Friedman E, Spiegel A. 1991 Activating mutations of the stimulatory G protein in the McCune-Albright syndrome. *N Engl J Med*. 325:1688-1695.
7. Schwindinger W, Francomano C, Levine M. 1992 Identification of a mutation in the gene encoding the α subunit of the stimulatory G protein of adenylyl cyclase in McCune-Albright syndrome. *Proc Natl Acad Sci USA*. 89:5152-5156.
8. Canalis E, Reardon G, Caldarella AM. 1982 A more specific liquid chromatographic method for free cortisol in urine. *Clin Chem*. 28:2418-2420.
9. Gross-Bellard M, Oudet P, Chambon P. 1973 Isolation of high-molecular-weight DNA from mammalian cells. *Eur J Biochem*. 36:32-38.
10. Boyum A. 1968 Isolation of mononuclear cells and granulocytes from human blood. *Scand J Clin Lab Invest*. 21(Suppl 1):77-89.
11. Chomczynski P, Sacchi N. 1987 Single-step method of RNA isolation by guanidinium-thiocyanate-phenol-chloroform extraction. *Anal Biochem*. 162:1569-1571.
12. Lyons J, Landis CA, Harsh G, et al. 1990 Two G protein oncogenes in human endocrine tumors. *Science*. 249:655-659.
13. Kozasa T, Itoh H, Tsukamoto T, Kaziro Y. 1988 Isolation and characterization of the human $G_{\alpha s}$ gene. *Proc Natl Acad Sci USA*. 85:2081-2085.
14. Saiki R, Gelfand D, Stoffel S, et al. 1988 Primer-directed enzymatic amplification of DNA with a thermostable DNA polymerase. *Science*. 239:487-491.
15. Eckert RI. 1989 DNA sequencing. In: Ansel, Brent, Kingston, Moore DD, Seidman JG, Smith JA, Struhl K, eds. *Current protocols in molecular biology*. New York: Wiley Interscience; 7.0.1-7.7.31.
16. Scully RE. 1975 Case records of the Massachusetts General Hospital (case 4-1975). *N Engl J Med*. 292:199-203.
17. Grant D, Martinez L. 1983 The McCune-Albright syndrome without typical skin pigmentation. *Acta Paediatr Scand*. 72:477-478.
18. Landis CA. 1989 GTPase inhibiting mutations activate the α chain of Gs and stimulate adenylyl cyclase in human pituitary tumors. *Nature*. 340:692-696.
19. Spiegel AM, Shenker A, Weinstein LS. 1992 Receptor-effector coupling by G proteins: implications for normal and abnormal signal transduction. *Endocr Rev*. 13:536-565.