

NIH RELAIS Document Delivery

NIH-10091507

NIH -- W1 J0588

PAMELA GEHRON ROBEY
CSDB/NIDR/NIH Bldng 30 Rm 228
30 CONVENT DRIVE MSC 4320
BETHESDA, MD 20892

ATTN:	SUBMITTED:	2001-12-14 11:24:23
PHONE: 301-496-4563	PRINTED:	2001-12-17 19:23:05
FAX: 301-402-0824	REQUEST NO.:	NIH-10091507
E-MAIL:	SENT VIA:	LOAN DOC 5297121

NIH	Fiche to Paper	Journal
TITLE:	JOURNAL OF CLINICAL ENDOCRINOLOGY AND METABOLISM	
PUBLISHER/PLACE:	Endocrine Society Bethesda Md	
VOLUME/ISSUE/PAGES:	1996 Nov;81(11):3839-42	3839-42
DATE:	1996	
AUTHOR OF ARTICLE:	Dotsch J; Kiess W; Hanze J; Repp R; Ludecke D; Blum WF; R	
TITLE OF ARTICLE:	Gs alpha mutation at codon 201 in pituitary adenom	
ISSN:	0021-972X	
OTHER NOS/LETTERS:	Library reports holding volume or year 0375362 8923825	
SOURCE:	PubMed	
CALL NUMBER:	W1 J0588	
REQUESTER INFO:	AB424	
DELIVERY:	E-mail: probey@DIR.NIDCR.NIH.GOV	
REPLY:	Mail:	

NOTICE: THIS MATERIAL MAY BE PROTECTED BY COPYRIGHT LAW (TITLE 17, U.S. CODE)

-----National-Institutes-of-Health,-Bethesda,-MD-----

CLINICAL CASE SEMINAR

G_sα Mutation at Codon 201 in Pituitary Adenoma Causing Gigantism in a 6-Year-Old Boy with McCune-Albright Syndrome*

J. DÖTSCH, W. KIESS, J. HÄNZE, R. REPP, D. LÜDECKE, W. F. BLUM, AND W. RASCHER

Department of Pediatrics, University of Giessen (J.D., W.K., J.H., R.R., W.F.B., W.R.), Giessen; and the Department of Neurosurgery, University of Hamburg (D.L.), Germany

In children, pituitary tumors causing gigantism are very rare, and G_sα mutations in tumor tissue have not been reported.

A 6.5-yr-old boy was referred with a body height of 149.7 cm (SD score, +5.9) and a growth velocity of 13 cm/yr (>99th percentile). Insulin-like growth factor I (IGF-I) and IGF-binding protein-3 (IGFBP-3) levels were 753 μg/L and 5.4 mg/L, respectively (>99th percentile), and GH levels were not suppressible by glucose (minimal level, 37 μg/L). The basal PRL level was 1316 mU/L. A cranial magnetic resonance imaging (MRI) scan revealed a 1.8 × 1.8-cm pituitary tumor. Osseous lesions suggestive of fibrous dysplasia were seen on MRI scan (occipital scull) and x-rays (humerus). After pretreatment with octreotide, transnasal surgery was performed. A pituitary adenoma was largely removed, as evidenced by MRI imaging and a decrease in/normalization of GH, PRL, IGF-I, and IGFBP-3 levels.

Tumor tissue stained positive for GH and PRL immunoreactivity. In tumor tissue DNA a single point mutation leading to an exchange of Arg to Cys at codon 201 of G_sα was revealed by PCR and automated sequencing. Restriction analysis discriminating between the mutated and nonmutated allele confirmed the mutation. We hypothesize that the mutation led to the development of McCune-Albright syndrome (MAS) with pituitary adenoma, causing gigantism in this child.

Mutations of the α-subunit of stimulatory GTP-binding proteins, G_sα, have been shown to be related to the development of pituitary adenomas (1, 2). The mutation leads to constitutive activation of the G_s proteins, causing increased adenylate cyclase activity. This increased second messenger activation is thought to be tumorigenic (3, 4). Activating point mutations for the human G_sα gene have been shown in codon 201 (Arg) and 227 (Glu) of exons 8 and 9, respec-

tively. The oncogene generated by these mutations is termed *gsp*. In children, pituitary tumors causing gigantism are very rare, and G_sα mutations in tumor tissue have not been reported.

Another rare condition associated with mutations of the G_sα gene is the MAS (5, 6). MAS is a sporadic disease characterized by polyostotic fibrous dysplasia, café-au-lait spots, precocious puberty, and multiple endocrinopathies. Affected tissues in patients with MAS have been shown to be *gsp* positive (5–7).

Case report

A 6.5-yr-old boy was presented with a body height of 149.7 cm (SD score, +5.9; Fig. 1) (8) and a growth velocity of 13 cm/yr (>99th percentile). Signs of precocious puberty were found (pubes II, testicular volume, 4 mL) (9). No café-au-lait spots and no symptoms or signs of other pituitary hormone disturbances were found. Target height was 177 cm (44th percentile). The mother's menarche had occurred at 13 yr.

When first seen, the patient's bone age was accelerated by 3.5 yr (Fig. 1) (10). IGF-I and IGFBP-3 were far above the 99th percentile, and basal GH and PRL levels were elevated (Table 1A). GH was not suppressible by oral glucose tolerance test. Other endocrine function tests were normal or only slightly beyond the normal range (Table 1A). A MRI scan of the brain showed a 1.8 × 1.8-cm pituitary tumor (Fig. 2A) and a squamous osseous occipital lesion. The latter as well as an osseous lesion of the right humerus seen on x-ray were suggestive of fibrous dysplasia. Perimetry was normal.

Therapy with octreotide (two daily doses of 100 μg, sc) was started, decreasing the growth rate to 3 cm/yr and slightly lowering IGF-I, IGFBP-3, and GH levels (Table 1B). Enucleation of the adenoma (Fig. 2B) led to near normalization of PRL and GH, and a slow but steady decline of IGF concentrations (Table 1B). Three months after surgery, the growth rate rose again to 12 cm/yr. Currently, under treatment with two daily doses of 100 μg octreotide, sc, growth rate has dropped to 4.2 cm/yr (GH and IGFs; Table 1B).

Materials and Methods

Tissue origin and immunostaining

Tumor tissue obtained at surgery was immediately frozen in liquid nitrogen for hormone immunostaining and DNA extraction. Frozen sections of tumor tissue were prepared and stained for GH, PRL, TSH, FSH, LH, and ACTH immunohistochemistry.

Received May 3, 1996. Revision received June 27, 1996. Accepted July 2, 1996.

Address all correspondence and requests for reprints to: Wolfgang Rascher, M.D., Department of Pediatrics, Feulgenstrasse 12, D-35385 Giessen, Germany.

* This work was supported in part by a grant from the Deutsche Forschungsgemeinschaft (Ra 326/3-2).

DNA preparation, PCR techniques, and sequencing

DNA was prepared from homogenized tumor tissue under standard conditions, using cell lysis and DNA preparation techniques (11). Lymphocyte DNA of the patient was extracted with a commercial kit (QIAamp blood kit, Qiagen, Hilden, Germany). PCR was carried out with 0.2 μ g genomic DNA using *Taq* polymerase (Boehringer, Mannheim, Mannheim, Germany) and 0.8 μ mol/L of the respective oligonucleotide primers in a volume of 100 μ L and a deoxynucleotide concentration of 0.5 mmol/L. The following primer pairs for $G_s\alpha$ were used (12): exon 8 (210 bp), 5'-CTACTCCAGACCTTTGCTTAA-3' (P1) and 5'-ACAGCTGGTTATTCCAGAGGA-3' (P2); and exon 9 (170 bp), 5'-GTTTCTTGACATTACCCCACT-3' (P3) and 5'-AGCGACCCTGATC-CCTAACAAC-3' (P4). Forty PCR cycles were carried out in a Trioblock (Biometra, Göttinger, Germany) as follows: 90 s at 94 C, 90 s of annealing at 60 C, and 60 s of extension at 72 C.

The PCR products corresponding to the predicted lengths of 210 bases (exon 8) and 170 bases (exon 9) were ligated into a T-tailed pGEM5 plasmid (Promega, Madison, WI). After transfection in *Escherichia coli*

(JM 109, Promega), eight recombinant colonies from the patient's lymphocyte and pituitary tumor DNA, respectively, were sequenced using an automated sequencer (Perkin-Elmer, Weiterstadt, Germany).

Restriction enzyme digestion

For detection of the C to T mutation in base 442 (DNA sequence from the EMBL Gene Bank, Heidelberg, Germany; access no. M21142) (13), a 258-bp segment of $G_s\alpha$ was amplified. In one of the primers, a thymidine, normally present at position 439 in the mutated and wild-type genes, was replaced by adenine. This change generated a specific recognition site for the *PvuII* restriction enzyme (Life Technologies, Eggenstein, Germany), yielding two fragments (235 and 23 bp) when base 442 of $G_s\alpha$ was mutated from C to T. The primer sequences were 5'-TTGTTTCAG-GACCTGCTTCGACGC-3' (P5) and 5'-GGTTATTCCAGAGGGACT-GGGGTGA-3' (P6). Similarly, a specific recognition site for the *XmaIII* restriction enzyme was created, yielding 22- and 236-bp fragments when no mutation in base 442 was present. The primer sequences were 5'-TTGTTTCAGGACCTGCTTCGCGGC-3' (P7) and 5'-GGTTATTCCA-GAGGGACTGGGGTGA-3' (P8).

After PCR amplification and incubation with the appropriate restriction enzyme, the digested samples were analyzed by gel electrophoresis on a 3% agarose gel (MetaPhor, Biozym, Oldendorf, Germany).

Results

Immunohistochemical stains were positive for GH and PRL (20% and 10% of the cells, respectively).

PCR analysis of genomic $G_s\alpha$ DNA from the patient's tumor tissue revealed a single point mutation of C to T at position 442 in exon 8, leading to a base exchange of arginine to cysteine in codon 201 of $G_s\alpha$ in five of eight PCR-generated clones. No mutation was found in exons 8 and 9 of DNA from the patient's lymphocytes.

The sequencing results were confirmed by restriction enzyme digestion (Fig. 3).

Discussion

A mixed GH- and PRL-secreting pituitary adenoma with a $G_s\alpha$ mutation of one allele at codon 201 caused gigantism in a 6.5-yr-old boy. GH-secreting tumors are very rare in childhood, and less than 15 cases have been reported to date

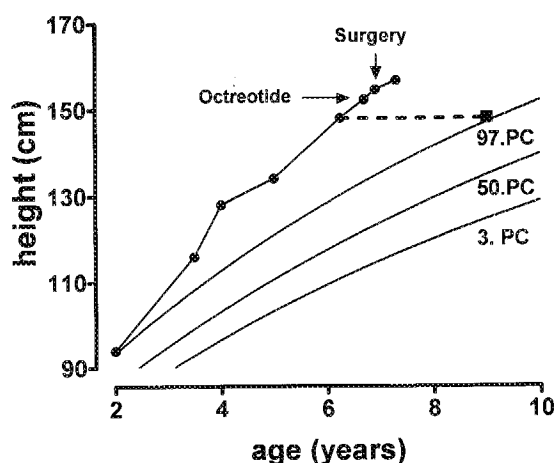

FIG. 1. Growth curve of a 6.5-yr-old boy with gigantism due to a mixed GH- and PRL-secreting pituitary adenoma with a $G_s\alpha$ mutation at codon 201 in exon 8. Third, 50th, and 97th percentiles are shown. The patient's length is represented by circles; bone age is shown by the square.

TABLE 1A. Endocrine function tests in a 6.5-yr-old patient with gigantism at first presentation

	First presentation (3/95)
IGF-I (μ g/L; / 5th–95th percentile, 54–220)	753 (>99th percentile)
IGF-BP3 (mg/L; / 5th–95th percentile, 1.7–3.6)	5.4 (>99th percentile)
Basal GH (μ g/L; normal, <5 μ g/L)	44.9
PRL (mU/L; normal, 20–350 mU/L)	1316
fT ₃ , fT ₄ , TSH (normal, 2–4.5 ng/L, 8–20 ng/L, 0.5–4 mU/L, respectively)	3 ng/L, 13 ng/L, 1.6 mU/L
Testosterone (ng/L; normal, 40–110 ng/L)	380
17-Hydroxyprogesterone (ng/L; normal, <630 ng/L)	1200
Oral glucose tolerance test (minimal and basal GH, μ g/L; normal, <2 μ g/L)	37 and 44.9
CRH test (cortisol before and after CRH; normal, >20 μ g/L)	39 and 85 μ g/L
TRH test (TSH before and after TRH; normal after TRH, >2.5 mU/L)	TSH: 1.1 and 7.9 mU/L
LHRH test (before and after LHRH)	LH: 0.1 and 0.5 mU/L FSH: <0.2 and 1.1 mEq/mL
GH-binding protein (pmol/L; normal, 200–400 pmol/L)	299

TABLE 1B. Endocrine function in a 6.5-yr-old patient with gigantism during the course of treatment

	After octreotide treatment (2 \times 100 μ g; 6/95)	After partial adenomectomy (9/95)	During second octreotide treatment (2 \times 100 μ g; 1/96)
IGF-I (μ g/L)	532 (>99th percentile)	502 (>99th percentile)	371 (>99th percentile)
IGFBP-3 (mg/L)	4.8 (>99th percentile)	5.0 (>99th percentile)	3.6 (95th percentile)
Basal GH (μ g/L)	3.6	11.4	1.8
PRL (mU/L)	864	150	148
GHBP (pmol/L)	578	327	

lym-
using

from
(13), a
lidine,
genes,
nition
stein,
of $G_s\alpha$
CAG-
ACT-
KmaIII
when
ere 5'-
CCA-

estric-
oresis

and

ient's
T at
inine
rated
from

n en-

with
ntism
are in
o date

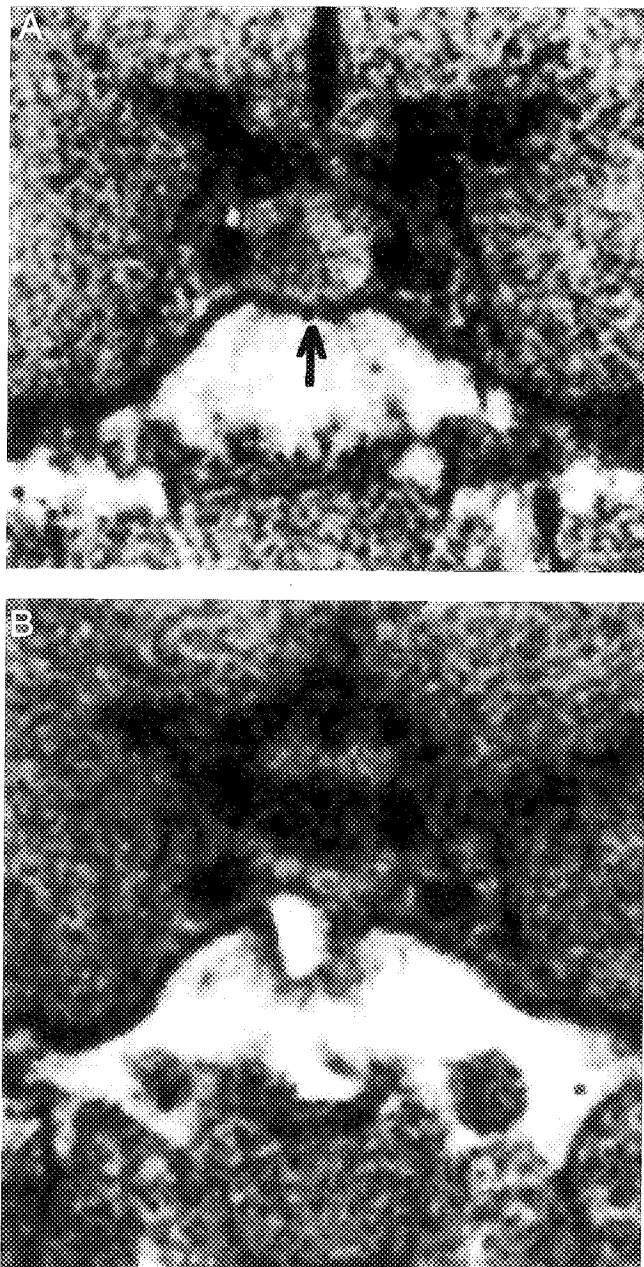

FIG. 2. Cranial MRI of a 6.5-yr-old patient with gigantism showing a 1.8×1.8 -cm cystic adenoma of the pituitary gland. A, preoperative MRI; B, MRI 2 months after enucleation of the adenoma.

(12, 14). In none of these children was a $G_s\alpha$ mutation detected, whereas in adult acromegalic patients from Western countries, the frequency of a mutation of $G_s\alpha$ is 30–45% in GH-secreting adenomas (1, 2, 15). A recent meta-analysis on 138 adults with a GH-producing adenoma suggests that *gsp*-positive patients are significantly older than *gsp*-negative adults (16), which may partially account for the fact that this mutation has not been found in tumor tissue of children until now.

However, the finding of a *gsp*-positive adenoma in our patient also has to be seen in context with the presence of MAS in this patient. MAS is known to be associated with

FIG. 3. Restriction enzyme digestion of a 258-bp fragment amplified from exon 8 of $G_s\alpha$. Primers P5 and P6 inserted a mutation, making the amplified fragment susceptible for digestion by *PvuII* if a C to T mutation leading to a base exchange of arginine to cysteine in codon 201 was present, yielding a DNA fragment with a length of 235 bp. Primers P7 and P8 introduced a restriction site for *XmaIII* if no mutation was present, yielding a DNA fragment with a length of 236 bp. The results indicate a mutation in base 442 in 50% of the tumor tissue DNA and a complete absence of the mutation in base 442 in DNA from the patient's lymphocytes. L, DNA obtained from lymphocytes; T, DNA obtained from tumor tissue. 1: P7, P8, *XmaIII*; 2: P7, P8, *PvuII*; 3: P5, P6, *XmaIII*; 4: P5, P6, *PvuII*.

endocrine abnormalities, including pituitary tumors. In the pituitary adenomas of two patients with MAS, aged 17 and 33 yr, a $G_s\alpha$ mutation was found (6, 7). In one of these patients, the mutation was also found in osseous lesions (6). Other affected tissues of patients with MAS are usually *gsp* positive as well, but no mutations are found in the patients' blood (6). This observation is consistent with the absence of a $G_s\alpha$ mutation in the lymphocytes from our patient. In the present study, biopsies from tissues other than the pituitary gland were not justified for diagnostic or therapeutic reasons.

In summary, we hypothesize that the single point mutation in exon 8 of $G_s\alpha$ led to the development of MAS with pituitary adenoma causing gigantism in this child.

Acknowledgments

The excellent technical assistance of Mrs. C. Magel is gratefully acknowledged. We thank Prof. Willig, Children's Hospital, University of Hamburg, for his kind support. We are also grateful to Dr. C. Strasburger, University of Munich, for the measurements of GH-binding protein. We thank Prof. H. Traupe, University of Giessen, for the magnetic resonance images.

References

- Landis CA, Harsh G, Lyons J, Davis RL, McCormick F, Bourne HR. 1990 Clinical characteristics of acromegalic patients whose pituitary tumors contain mutant G_s protein. *J Clin Endocrinol Metab*. 71:1416–1420.
- Lyons J, Landis CA, Harsh G, et al. 1990 Two G protein oncogenes in human endocrine tumors. *Science*. 249:655–659.
- Landis CA, Masters SB, Spada A, Pace AM, Bourne HR, Vallar L. 1989 GTPase inhibiting mutations activate the alpha chain of G_s and stimulate adenylyl cyclase in human pituitary tumours. *Nature*. 40:692–696.
- Dumont JE, Jauniaux JC, Roger PP. 1989 The cyclic AMP-mediated stimulation of cell proliferation. *Trends Biochem Sci*. 14:67–71.
- Weinstein LS, Shenker A, Gejman PV, Merino MJ, Friedman E, Spiegel AM. 1991 Activating mutations of the stimulatory G protein in the McCune-Albright syndrome. *N Engl J Med*. 325:1688–1695.
- Shenker A, Weinstein LS, Sweet DE, Spiegel AM. 1994 An activating G_s alpha mutation is present in fibrous dysplasia of bone in the McCune-Albright syndrome. *J Clin Endocrinol Metab*. 79:750–755.
- Shenker A, Weinstein LS, Moran A, et al. 1993 Severe endocrine and non-endocrine manifestations of the McCune-Albright syndrome associated with activating mutations of stimulatory G protein G_s . *J Pediatr*. 123:509–518.
- Prader A, Largo RH, Molinari L, Issler C. 1989 Physical growth of Swiss

- children from birth to 20 years of age. First Zurich longitudinal study of growth and development. *Helv Paediatr Acta*. 52(Suppl):1-125.
9. Marshall WA, Tanner JM. 1970 Variations in the pattern of pubertal changes in boys. *Arch Dis Child*. 45:13-23.
 10. Greulich WW, Pyle SI. 1959 Radiographic skeletal development of the hand and wrist, 2nd ed. Stanford: Stanford University Press.
 11. Miller SA, Dykes DD, Polesky HF. 1988 A simple salting out procedure for extracting DNA from human nucleated cells. *Nucleic Acids Res*. 16:1215.
 12. Dubuis JM, Deal CL, Drews RT, et al. 1995 Mammosomatotroph adenoma causing gigantism in an 8-year old boy: a possible pathogenetic mechanism. *Clin Endocrinol (Oxf)*. 42:539-549.
 13. Kozasa T, Itoh H, Tsukamoto T, Kaziro Y. 1988 Isolation and characterization of the human Gs alpha gene. *Proc Natl Acad Sci USA*. 85:2081-2085.
 14. Lüdecke DK, Herrmann HD, Schulte FJ. 1987 Special problems with neurosurgical treatments of hormone-secreting pituitary adenomas in children. *Prog Exp Tumor Res*. 30:362-370.
 15. Clementi E, Maggaretti N, Meldolesi J, Taramelli R. 1990 A new constitutively activating mutation of the Gs protein alpha subunit-gsp oncogene is found in human pituitary tumours. *Oncogene*. 5:1059-1061.
 16. Yang I, Park S, Woo MRJ, Kim S, Kim J, Kim Y, Choi Y. 1996 Characteristics of gsp-positive growth hormone-secreting pituitary tumors in Korean acromegalic patients. *Eur J Endocrinol*. 134:720-726.

First EFES Postgraduate Basic Endocrinology Course
Molecular Biology Applied to Endocrinology
Carcassonne, France
April 17-19, 1997

The first Postgraduate Basic Endocrinology Course of the European Federation of Endocrine Societies will be held in Carcassonne, France, April 17-19, 1997. The course will give the required background information and the approaches and techniques used in modern endocrine research. The objectives will be achieved through state-of-the-art lectures, workshop sessions, and extensive faculty / attendee interaction. This course is intended for research and clinical post-doctoral fellows, graduate and medical students, and post-graduate endocrinologists.

For further information, please contact: Pr. F. Bayard, Endocrinology and Cell Communication, INSERM U397, Institut Louis Bugnard, 1 avenue Jean Poulhès, 31054 Toulouse Cedex, France. Fax: +33-61-32-21-Francis.Bayard@ranguel.inserm.fr.