

NIH RELAIS Document Delivery

NIH-10098642

NIH -- W1 CA547

PAMELA GEHRON ROBEY
CSDB/NIDR/NIH Bldng 30 Rm 228
30 CONVENT DRIVE MSC 4320
BETHESDA, MD 20892

ATTN:	SUBMITTED:	2001-12-28 05:25:05
PHONE: 301-496-4563	PRINTED:	2001-12-28 12:01:10
FAX: 301-402-0824	REQUEST NO.:	NIH-10098642
E-MAIL:	SENT VIA:	LOAN DOC 5385350

NIH	Fiche to Paper	Journal
TITLE:	JOURNAL (CANADIAN DENTAL ASSOCIATION)	
PUBLISHER/PLACE:	The Association, Ottawa, Ont. :	
VOLUME/ISSUE/PAGES:	1993 Nov;59(11):931-4	931-4
DATE:	1993	
AUTHOR OF ARTICLE:	Bohay RN; Daley T	
TITLE OF ARTICLE:	Osteosarcoma and fibrous dysplasia: radiographic f	
ISSN:	0709-8936	
OTHER NOS/LETTERS:	Library reports holding volume or year 7907605 8252452	
SOURCE:	PubMed	
CALL NUMBER:	W1 CA547	
REQUESTER INFO:	AB424	
DELIVERY:	E-mail: probey@DIR.NIDCR.NIH.GOV	
REPLY:	Mail:	

NOTICE: THIS MATERIAL MAY BE PROTECTED BY COPYRIGHT LAW (TITLE 17, U.S. CODE)

-----National-Institutes-of-Health,-Bethesda,-MD-----



Osteosarcoma and Fibrous Dysplasia: Radiographic Features In the Differential Diagnosis: A Case Report

R.N. Bohay, DMD, MRCD(C)

T. Daley, DDS, M.Sc., FRCD(C)

London, Ont.

ABSTRACT

A case of osteosarcoma misdiagnosed as fibrous dysplasia is presented to demonstrate the importance of an integrated diagnostic approach to oral lesions. The clinical and radiographic differences between fibrous dysplasia and osteosarcoma are reviewed.

SOMMAIRE

Dans cet article, on présente un cas de sarcome ostéogénique (ostéosarcome), diagnostiqué à tort comme une dysplasie fibreuse, afin de démontrer l'importance d'une approche intégrée pour diagnostiquer les lésions buccales de ce genre. De plus, on y examine les différences cliniques et radiologiques entre l'ostéosarcome et la dysplasie fibreuse.

Introduction

Monostotic fibrous dysplasia is a benign, slowly growing lesion that most often occurs in children. It usually remains active until the end of skeletal growth, although Henry¹ reports recrudescence during pregnancy. There is no sex predilection.² It can occur in either jaw and is most often found in the molar/premolar region of the maxilla.³ In the jaws, it is usually monostotic

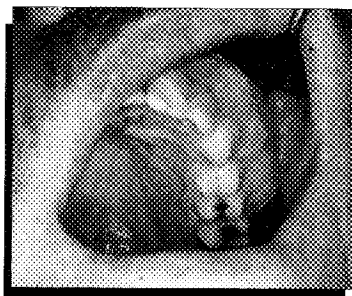

Fig. 1: Clinical appearance of maxillary fibrous dysplasia demonstrating the marked, fusiform expansion of the buccal cortex, and intact normal appearing mucosa.

and unilateral.³ Enlargement of the jaw typically appears as a relatively smooth, fusiform expansion, with the overlying mucosa being intact and normal in appearance (Fig. 1). Usually, the only symptom is swelling or facial asymmetry. Teeth may occasionally be displaced or prevented from erupting.

Microscopically, the lesion consists of a cellular fibrous stroma containing irregular, sometimes interconnecting, islands of bone that usually lack osteoblastic rimming. The cells do not exhibit malignant features and mitotic activity is not prominent. The lesional tissue fuses directly with surrounding bone without the formation of a fibrous capsule. Unless it is necessary for cosmetic or functional reasons, no treatment is required.

Osteosarcoma is a malignant, often fatal disease of bone that occurs more often in young adult males.^{4,5} In the jaws, osteosarcoma tends to occur somewhat later than in the long bones, usually in the third⁶ or fourth⁷ decade. The initial symptom is often asymptomatic, localized swelling that exhibits a variable growth rate. As the lesion progresses, pain, loosening of teeth, paresthesia, toothache and gingival bleeding may also occur. Microscopically, there are several variants of the malignancy. All exhibit areas of bone or osteoid associated with malignant osteoblasts or less differentiated cells. The tumors may show areas of malignant fibrous or cartilaginous tissue. Mitotic activity is usually present. The neoplasm characteristically invades into surrounding structures, often perforating cortical plates. Treatment consists of resection accompanied by chemotherapy or radiotherapy. The five-year survival rate for osteosarcoma of the jaws is reported to be 32 per cent.⁴ For tumors that are specific to the maxilla, however, the survival rate is reported to be 25.8 per cent.⁷

Both monostotic fibrous dysplasia and osteosarcoma may affect the jaw bones, producing bony swellings. Initially, both lesions may be asymptomatic, but their eventual biologic behaviors are

JOURNAL

November/
Novembre
1993
Vol. 59
No. 11



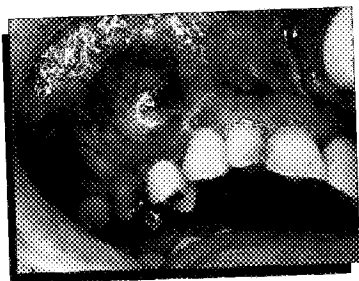

Fig. 2: Clinical appearance of osteosarcoma demonstrating the non-ulcerated mucosa and lobulated appearance.



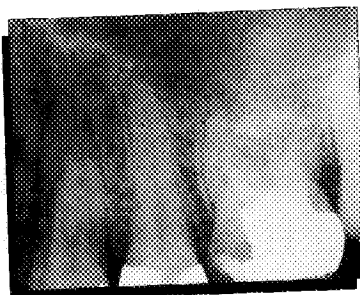

Fig. 4: Maxillary periapical view of osteosarcoma demonstrating the appearance of calcification within the altered bone pattern.

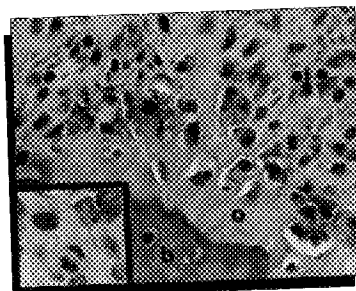

Fig. 6: Microscopically, the osteosarcoma consisted of irregular, malignant cells associated with bone (b) and osteoid (o). Mitotic activity was evident (inset). (H & E, magnification x400, inset: H & E, magnification x400).



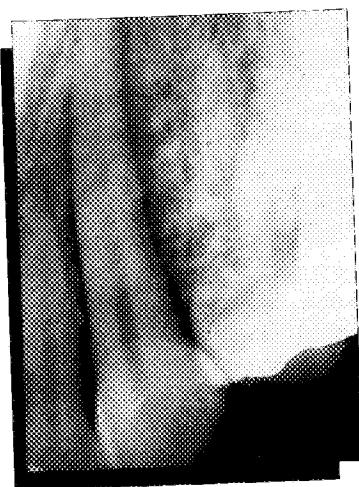

Fig. 3: Maxillary periapical view of osteosarcoma demonstrating the "moth-eaten" poorly-delineated bone pattern and irregular widening of the periodontal ligament space about the cuspid.

Fig. 5: Overexposed copy film of lateral maxillary occlusal view demonstrating irregular osseous spiculation extending at right angles from the buccal cortex.

dramatically different. This case report stresses the radiologic differences.

Case Report

A 36-year-old, healthy Caucasian female developed a bony, hard, 1.0 cm dome-shaped mass on the buccal aspect of the right maxillary alveolar process in the region of the bicuspid. The lesion, which was asymptomatic and clinically resembled an exostosis, was surgically excised. At age 39, the patient returned with a 2.0 cm, painless, exophytic, bony, hard mass that had occurred in the same site as the previous lesion. It was again excised, and tissue was submitted to the pathology department at a large urban hospital for microscopic examination. A diagnosis of "benign fibro-osseous lesion consistent with fibrous dysplasia" was received. Eight months later, the

lesion recurred, growing to 3.0 cm. The patient was referred to an oral surgeon for investigation. On examination, a non-ulcerated, bony, hard, bi-lobed, sessile exophytic mass measuring 3.0 x 1.5 x 1.5 cm was found (Fig. 2). The lesion was painless and non-tender to palpation. The teeth were not loose and there was no gingival bleeding. Clinically, the lesion did not exhibit a fusiform growth pattern typical of fibrous dysplasia, nor were the age of onset, the recurrences or the rapid growth rate consistent with fibrous dysplasia. The possibility of malignant disease was considered and the patient was referred for radiographic examination.

Periapical and occlusal radiographs were obtained. The loss of lamina dura and an irregular widening of the periodontal ligament space around the right maxillary cuspid produced a ragged, moth-eaten appearance. Areas of irregular bone destruction and small areas of irregular opacification were noted near the maxillary right cuspid and first bicuspid (Fig. 3). The extent and borders of the lesion

were not well delineated. Although the teeth were not displaced, a slight resorption of the first bicuspid root was apparent. The antral floor between the roots of the second bicuspid and first molar was not clearly defined (Fig. 4), and the maxillary lateral occlusal view demonstrated a subtle change on the buccal aspect. This was better observed under a bright light. A copy film was overexposed to demonstrate irregular bony projections extending perpendicularly from the buccal cortex in the region of the bicuspid (Fig. 5). The radiographic appearance was consistent with osteosarcoma or chondrosarcoma. A periapical radiograph obtained seven months earlier demonstrated similar changes to those already described. Tissue sections of the lesion excised eight months previously were also obtained. They showed irregular islands and strands of bone and cartilage, containing and surrounded by polygonal- and spindle-shaped cells that exhibited malignant features. Mitotic figures were present in some areas (Fig. 6). A diagnosis of chondroblastic osteosarcoma was reached. The patient underwent a right hemimaxillectomy, followed by a course of chemotherapy (cisplatin, doxorubicin).

Discussion

Diagnosis is a clinical exercise that always requires appropriate consideration of all available information. This information is derived from the patient history, clinical findings, adjunctive test results and histopathologic findings. Often, it

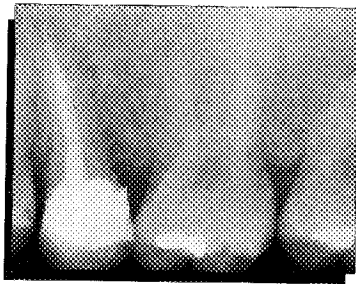

Fig. 7: Typical ground-glass appearance of fibrous dysplasia.

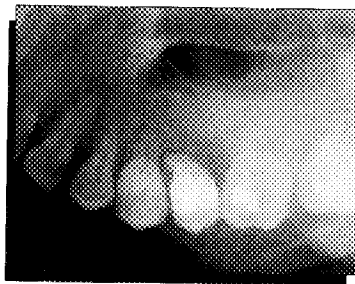

Fig. 8: Typical buccal expansion of maxillary fibrous dysplasia.



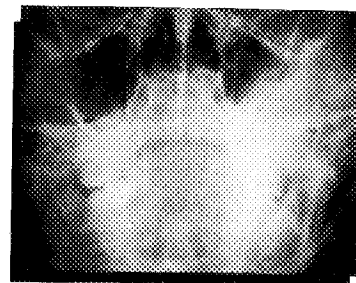

Fig. 9: Typical appearance of maxillary antrum being encroached on by fibrous dysplasia.

is the pathologist who provides the definitive tissue diagnosis. However, accurate microscopic diagnosis is often aided by patient history, clinical findings and test results. In the present case, communicating clinical and radiographic findings to the pathologist may have raised the level of suspicion of more serious disease.

Major differences in the biologic activity of fibrous dysplasia and osteosarcoma are reflected in their radiographic appearances, which vary from patient to patient. In the jaws, fibrous dysplasia typically has a homogeneous, granular, "ground glass" or "orange peel" type of appearance. Some areas of the lesion may have a "finger print" appearance (Fig. 7). In contrast, the internal structure of osteosarcoma may have a more variable appearance depending on the amount of bone destruction and production. Typically, irregular bone destruction is observed, producing a "moth-eaten" appearance. This may be superimposed by areas of irregular, variable-sized densities that have lost the normal appearance of trabecular bone (Figs. 3 and 4). The change in bone pattern may not be as obvious as in fibrous dysplasia, however, and a critical assessment of general bone pattern is required, as well as a good understanding of normal variation. The borders of fibrous dysplasia are not demarcated by either a radiopaque or radiolucent line. This often causes the lesion to be poorly delineated from the surrounding bone, although it may be quite apparent in some cases. It is usually difficult to identify the borders of osteosarcoma, and there may be areas of abnormal bone extending into areas of normal appearing

bone, producing an infiltrating appearance along bone marrow spaces. In the maxilla, fibrous dysplasia typically produces a fusiform, relatively uniform expansion with a smooth, thin cortical surface (Fig. 8), while osteosarcoma may rapidly perforate the relatively thin buccal cortex. Once perforation has occurred, a soft tissue mass may be identifiable beyond the normal confines of the bone. Variable amounts of irregular calcification may be seen within this mass. Irregular bony projections, classically described as "sun-ray" spiculation, may be seen perpendicular to the original cortical surface.

Occasionally, this lesion may present as a more solid, irregular mass of calcified material, extending at a right angle to the adjacent cortex (Fig. 5). This feature is not invariably observed (Vege et al⁸ reported it in only 32 per cent of cases), but its presence should be considered to be ominous. The effect of fibrous dysplasia on the teeth is variable. Often the teeth will appear in their usual positions. However, displacement of teeth or unerupted teeth may be seen and should not be considered unusual. Teeth that are prevented from eruption can give the clinician valuable information regarding the onset of the disorder. Displacement or impaction of teeth is not a feature of osteosarcoma. Resorption is rare,⁴ although it is apparent in this case (Fig. 3). Usually, the lamina dura or follicle cortex cannot be discerned in fibrous dysplasia. However, the periodontal ligament space is usually apparent unless it is obscured by the thickness of the bone. These latter two structures may reveal changes suggestive of malignant disease. Just as osteosarcoma will

rapidly destroy the buccal cortex, it can also destroy lamina dura. Neoplastic tissue may then invade the soft tissue of the periodontal ligament space, producing radiographic widening.

Finally, the effects of these two lesions on surrounding anatomical structures will differ. Fibrous dysplasia in the maxilla will often encroach on the maxillary antrum. This will produce a smaller appearing antral cavity on the affected side. Typically, the lesion will extend into the sinus from the posterior-inferior aspects and extend superiorly and medially to varying degrees (Fig. 9). However, the cortical boundaries of the sinus are maintained. Osteosarcoma will cause destruction of antral walls and may fill the antral cavity with a soft tissue mass that may contain calcification. In the mandible, fibrous dysplasia will occasionally cause a superior displacement of the canal, while osteosarcoma will cause destruction of canal boundaries.

Conclusion

This case demonstrates the need for an integrated approach to accurate diagnosis. Because dentists routinely expose and interpret their patients' radiographs, they must be aware of the radiographic features of aggressive disease. The ability to recognize normal, a variation from normal, and abnormality requires experience and a thorough evaluation of each radiograph exposed. General dentists must also realize that microscopic diagnosis is subject to error and often requires historical, clinical, and radiographic correlation to be accurate. ■



November/
November
1993
Vol. 59
No. 11



Dr. Bohay is an assistant professor in the faculty of dentistry at the University of Western Ontario.

Dr. Daley is an associate professor in the faculty of medicine at the University of Western Ontario.

Reprint requests to **Dr. R.N. Bohay**, Faculty of Dentistry, Dental Sciences Building, University of Western Ontario, London, ON N6A 5C1.

References

1. Henry, A. Monostotic fibrous dysplasia. *J Bone Joint Surg* 51B:300-306, 1969.
2. Regezi, J.A. and Sciubba, J.J. *Oral Pathology Clinical-Pathologic Correlations*. Toronto, W.B. Saunders Company, 1989, p. 372.
3. Worth, H.M. *Principles and Practice of Oral Radiologic Interpretation*. Chicago, Year Book Medical Publishers Inc., 1963, pp. 606-621.
4. Finkelstein, J.B. Osteosarcoma of the jaw bones. *Rad Clin North Am* 8:425-443, 1970.
5. Forteza, G., Colmefiero, B. and Lopez-Barea, F. Osteogenic sarcoma of the maxilla and mandible. *Oral Surg* 62:179-184, 1986.
6. Wilcox, J.W., Dukart, R.C., Kolodny, S.C. et al. Osteogenic sarcoma of the mandible: review of the literature and report of case. *J Oral Surg* 31:49-52, 1973.
7. High, C.L., Frew, A.L. and Glass, R.T. Osteosarcoma of the mandible. Report of a case. *Oral Surg* 45:678-684, 1978.
8. Vege, D.S., Borges, A.M., Aggrawal, K. et al. Osteosarcoma of the cranio-facial bones. *J Cranio-Max-Fac Surg* 19:90-93, 1991.

Help
UNICEF
Help
Children



Design featured
on a UNICEF card.

Buy UNICEF cards & gifts.



Contact:
UNICEF Canada 443 Mt. Pleasant Rd.
Toronto, Ont. M4S 2L8 Telephone (416) 482-4444
OR call toll-free 1-800-268-6364 (Operator 509)

CDA RETIREMENT SAVINGS PLAN

Unit values: (Funds are valued weekly)

Fund	Unit values at		12 Month Return %
	September 30, 1993	August 27, 1993	
Bond & Mortgage Fund	11.13138	11.14204	11.0%
Common Stock Fund	22.01201	22.46127	22.9%
Money Market Fund	65.25899	65.03895	5.6%
Balanced Fund	40.94906	41.29327	11.6%

G.I.C. Fund

Term	September 30, 1993	August 27, 1993
1 yr	4.50%	4.40%
2 yr	5.25%	5.25%
3 yr	5.90%	5.90%
4 yr	6.15%	6.10%
5 yr	6.50%	6.60%

(*Rates subject to change without notice.)

Total Assets (market value) of the Plan as of

September 30, 1993	August 27, 1993
\$186,847,082.30	\$187,560,099.00

For further information:



CDSPI

Write:

CDSPI
Retirement Services Dept.
Suite 710
100 Consilium Place
Scarborough, Ontario
M1H 3G8

or phone, toll free:

416-296-9401 Metro Toronto
1-800-561-9401 Service in English
Extensions:
252, 253, 254
1-800-665-9401 Service in French
1-416-296-8920 Fax.

ADVERTISERS' INDEX

Abel Computers	928
APM Sterngold	892
Ash Temple	IFC
Bausch & Lomb	903
Bisco Dental	IBC
Butler	OBC
CDA First Teeth.....	913
CDA Leasing	897
CDA Membership	949
CDA RSP	934
CDA — Taking Care of Business	936
CDSPI	898
CFDE	884
Chicago Dental Society	927
Colgate-Palmolive	888
East Coast District Dental Soc.....	896
Hawaii Dental Assoc.	906
Healthco	914
Hoechst-Roussel	868, 876
Ivoclar-Vivadent.....	871
Mercedes-Benz.....	890, 891
Oxyfresh	874
Premier Dental.....	879, 904, 948
Syntex	895, 900, 901
Teledyne	887
Wright Dental	872