

NIH RELAIS Document Delivery

NIH-10102428

NIH -- W1 OT518

PAMELA GEHRON ROBEY
CSDB/NIDR/NIH Bldng 30 Rm 228
30 CONVENT DRIVE MSC 4320
BETHESDA, MD 20892

ATTN:	SUBMITTED:	2002-01-04 12:06:55
PHONE: 301-496-4563	PRINTED:	2002-01-07 12:47:41
FAX: 301-402-0824	REQUEST NO.:	NIH-10102428
E-MAIL:	SENT VIA:	LOAN DOC 5432767

NIH	Fiche to Paper	Journal
TITLE:	OTOLARYNGOLOGIC CLINICS OF NORTH AMERICA	
PUBLISHER/PLACE:	W B Saunders Philadelphia Pa	
VOLUME/ISSUE/PAGES:	1988 Feb;21(1):103-18	103-18
DATE:	1988	
AUTHOR OF ARTICLE:	Stefanyszyn MA; Handler SD; Wright JE	
TITLE OF ARTICLE:	Pediatric orbital tumors.	
ISSN:	0030-6665	
OTHER NOS/LETTERS:	Library reports holding volume or year 0144042 2829096	
SOURCE:	PubMed	
CALL NUMBER:	W1 OT518	
REQUESTER INFO:	AB424	
DELIVERY:	E-mail: probey@DIR.NIDCR.NIH.GOV	
REPLY:	Mail:	

NOTICE: THIS MATERIAL MAY BE PROTECTED BY COPYRIGHT LAW (TITLE 17, U.S. CODE)

-----National-Institutes-of-Health,-Bethesda,-MD-----

Pediatric Orbital Tumors

Mary A. Stefanyszyn, MD,* Steven D. Handler, MD,† and
John E. Wright, MD‡

The appearance of an orbital mass in a child can be a frightening experience for parent and child alike. Proper management of these lesions requires a thorough knowledge of the types of orbital tumors seen in the pediatric age group (Table 1), the methods of detecting and evaluating local and distant disease, and the appropriate treatment. Some of these lesions may require a multidisciplinary approach, with the cooperation of the pediatrician, ophthalmologist, orbital or oculoplastic surgeon, otolaryngologist, plastic surgeon, neurosurgeon, and oncologist.

CONGENITAL DEVELOPMENT CYSTS

Dermoid and Epidermoid Cysts

Dermoid cysts present in the preschool child as painless, elevated nodules, most frequently seen along the superotemporal orbital rim (Fig. 1). However, they can occur superonasally or deep within the orbit. The posterior dermoids present at an older age, as they grow and produce proptosis. Dermoids are thought to occur as a result of entrapped epidermal tissue along bony sutures during embryonic development.^{12,14} The epidermal anlage develops into a cyst, lined by keratinizing epidermis with a stalk, usually to the zygomaticofrontal or nasofrontal suture. If the cyst wall contains adnexal structures, such as hair follicles, sweat glands, or sebaceous glands, it is referred to as a dermoid; if no adnexal structures are found in the cyst wall, it is considered an epidermoid. On CT scanning the cyst has a lucent low-density lumen, and in longstanding cases can display bony erosion secondary to cyst expansion (Fig. 2). Treatment consists of complete cyst removal, usually in the

* Clinical Associate, University of Pennsylvania; Assistant Surgeon, Wills Eye Hospital, Philadelphia, Pennsylvania

† Associate Professor of Otorhinolaryngology, University of Pennsylvania School of Medicine and Children's Hospital of Philadelphia, Philadelphia, Pennsylvania

‡ Consultant Surgeon and Director of Orbital Clinic, Moorsfield Eye Hospital, London, England

Table 1. *Orbital Tumors in Children*

<i>Congenital Development Cysts</i>	<i>Fibro-osseous Tumors</i>
Dermoid	Fibrous dysplasia
Teratoma	Ossifying fibroma
Microphthalmos with cyst	Osteoma
<i>Vascular Tumors</i>	<i>Metastatic Tumors</i>
Capillary hemangioma	Neuroblastoma
Lymphangioma	Ewing's sarcoma
<i>Mesenchymal Tumors</i>	Leukemia
Rhabdomyosarcoma	
<i>Neural Tumors</i>	
Glioma	
Neurofibroma	

preschool years. Cyst rupture or incomplete removal can result in a lipogranulomatous inflammatory reaction, which is difficult to treat.¹⁹

Teratoma

Teratoma, a congenital tumor arising from aberrant germ cells, presents at birth with dramatic exophthalmos (Fig. 3).¹ Although benign, orbital teratomas are massive and can extend intracranially.¹⁹ Histopathologically, all three embryonic layers—ectoderm, endoderm, and mesoderm—are represented. Teratomas are cystic; they contain numerous epidermoid cysts and embryonic forms of mucin-secreting gastrointestinal mucosa. CT scanning reveals a heterogeneous lesion with

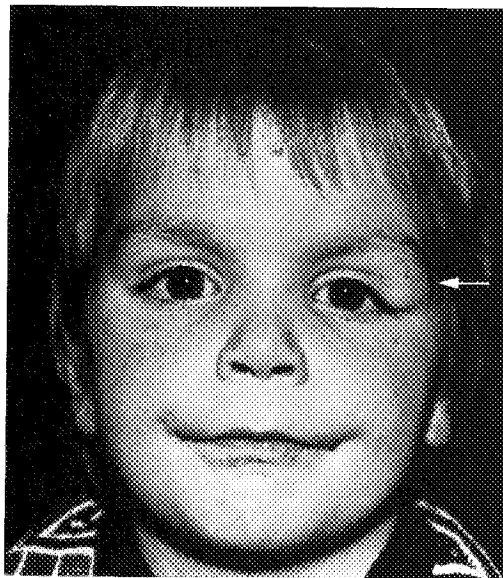

Figure 1. Dermoid cyst located superotemporally along the left orbital rim, with a stalk to the zygomaticofrontal suture.

Fibro-osseous Tumors

Fibrous dysplasia
Ossifying fibroma
Osteoma

Metastatic Tumors

Neuroblastoma
Ewing's sarcoma
Leukemia

complete removal can result in a
n, which is difficult to treat.¹⁹

ing from aberrant germ cells,
mos (Fig. 3).¹ Although benign,
end intracranially.¹⁹ Histopath-
—ectoderm, endoderm, and
as are cystic; they contain nu-
c forms of mucin-secreting gas-
als a heterogeneous lesion with

Figure 2. CT scan of a long-standing dermoid cyst of the right orbit. Note bony erosion and fossa formation.



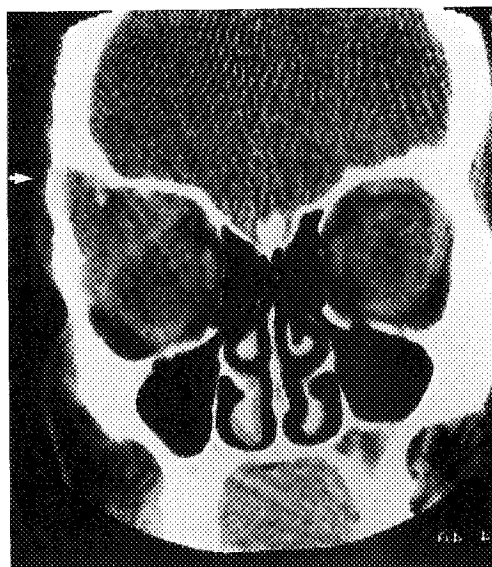

many cystic cavities and intracranial involvement (Fig. 4). Treatment consists of a combined neurosurgical and orbital approach immediately after birth, with preservation of the globe whenever possible.^{3,14,17}

Microphthalmos with Cyst

A failure of closure of the embryonic fissure can result in a cystic prolapse of the neuroretinal tissue into the orbit from a nonfunctioning globe.³⁶ This condition is usually unilateral and the cyst can enlarge, causing proptosis and sometimes obscuration of the microphthalmic

Figure 1. Dermoid cyst located superotemporally along the left orbital rim, with a stalk to the zygomaticofrontal suture.

Figure 3. Orbital teratoma presenting at birth with dramatic exophthalmos (Courtesy of F.A. Jakobiec, M.D., New York City.)



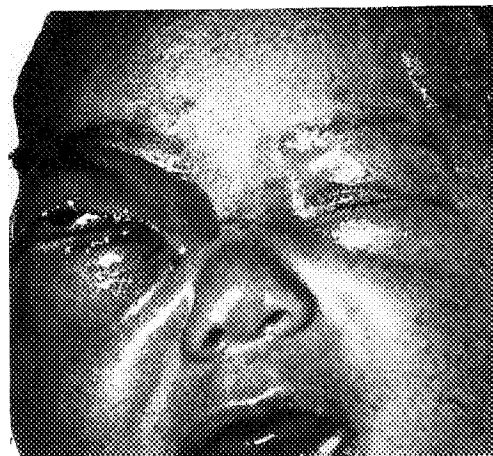

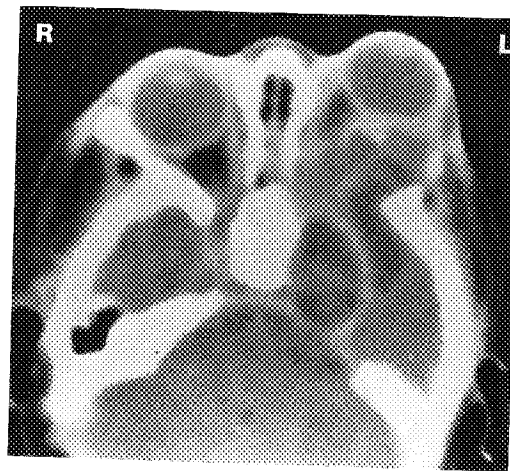

Figure 4. CT scan of orbital teratoma. Note the defect in the left sphenoid bone, with extension of the heterogeneous, retrobulbar, multicyclic mass lesion into the temporal globe (Courtesy of D.H. Birstadt, M.D., Springfield, Illinois.)

globe. If the globe is totally microphthalmic, with no visual potential, an enucleation and excision of the cyst can be performed at the same time. The socket can then be reconstructed with a ball implant. If the globe is normal in appearance, or has some visual potential, an attempt should be made to excise the cyst, close the scleral defect, if any, and preserve the globe.

VASCULAR TUMORS

Capillary Hemangioma

Capillary hemangiomas develop within the first few weeks of life, and continue to grow until 2 or 3 years of age, at which time they spontaneously begin to involute. Although benign, capillary hemangiomas are invasive, unencapsulated, and hypercellular. They consist of lobular sheets of endothelial cells that surround small, capillary-like vascular spaces. The superficial lesions have the typical reddish strawberry appearance, whereas the deeper lesions can present with proptosis or eyelid swelling without the overlying skin changes. When the deeper lesions evolve rapidly, they can simulate malignancies such as rhabdomyosarcoma, and biopsy is indicated (Fig. 5). The upper eyelid is most commonly involved, resulting in amblyopia from occlusion of the pupil or from induced refractive error (Fig. 6).^{8,31} In rapidly proliferating lesions, ulceration, bleeding, necrosis, and infection can occur. As these lesions involute, after their initial growth spurt, conservative management is indicated. However, if the lesion creates a severe cosmetic blemish, causes amblyopia, traps platelets causing a coagulopathy, causes high output cardiac failure, or is necrotic or infected secondary to breakdown of overlying skin, then treatment is indicated. Diffuse lesions are treated with systemic steroids or intralesional steroid injections.^{2,13,26} In rare cases, excision of circumscribed lesions in the anterior orbit, or ligation or embolization of major arterial feeders, is indicated.^{8,22}

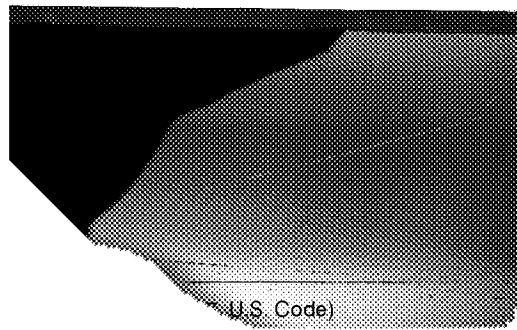

Figure 4. CT scan of orbital teratoma. Note the defect in the left sphenoid bone, with extension of the heterogeneous, retrobulbar, multicystic mass lesion into the temporal globe (Courtesy of D.H. Birstadt, M.D., Springfield, Illinois.)

Figure 5. Superficial biopsy of a capillary hemangioma to rule out malignancy.



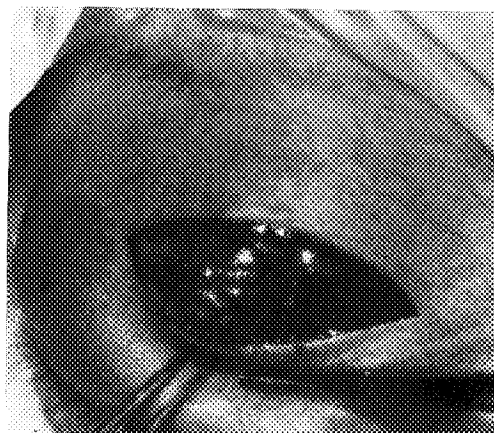

Lymphangioma

Lymphangiomas are first noted in the preschool years. They present as soft, bluish masses, usually in the superonasal quadrant, and often have a cystic conjunctival component (Fig. 7). Posterior tumors can lie dormant for long periods of time, presenting suddenly, with painful proptosis secondary to spontaneous hemorrhage within the lesion. Histopathologic examination reveals attenuated channels lined by endothelial cells and filled with serous fluid or blood. Scattered lymphoid tissue is present in the stroma and may account for increased proptosis during infections. Debate continues as to whether this lesion is of venous or lymphatic

TUMORS

in the first few weeks of life, as of age, at which time they are benign, capillary hemangiomas. They consist of a proliferation of small, capillary-like vessels. The typical reddish strawberry appearance can present with proptosis or changes. When the deeper lesions are malignancies such as rhabdomyosarcoma (Fig. 5). The upper eyelid is most commonly affected from occlusion of the pupil (Fig. 6).^{8,31} In rapidly proliferating lesions, infection can occur. As these lesions grow, conservative management creates a severe cosmetic blemish. Using a coagulopathy, causes infection secondary to breakdown of the lesion. Diffuse lesions are treated with steroid injections.^{2,13,26} In lesions in the anterior orbit, or in the orbit, is indicated.^{8,22}

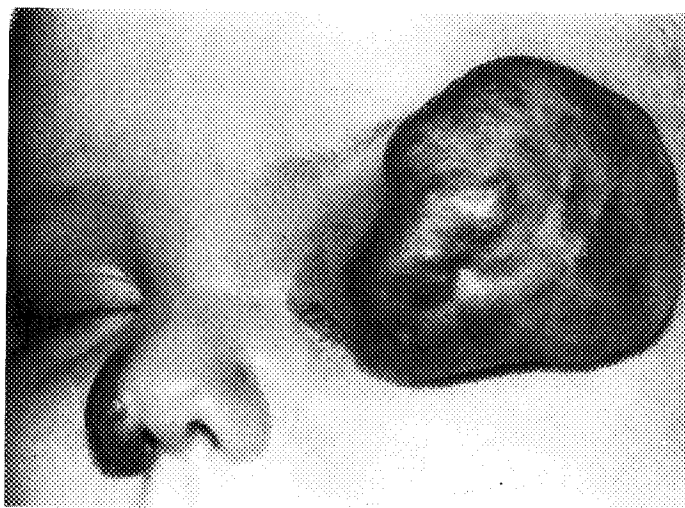

Figure 6. Typical strawberry-like capillary hemangioma of the left upper lid with occlusion of the visual axis. Note another capillary hemangioma on the nose.



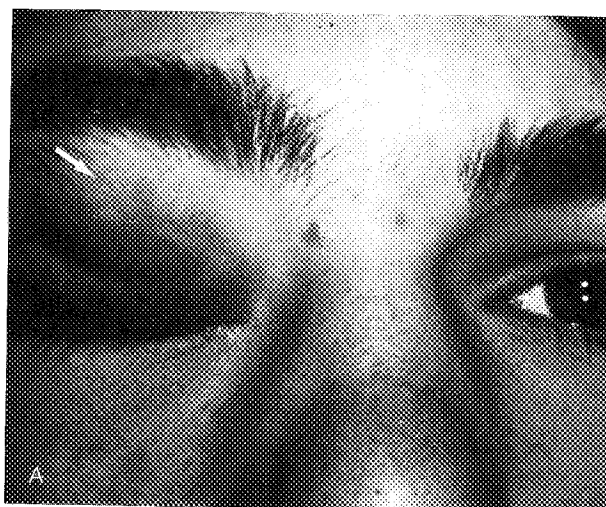

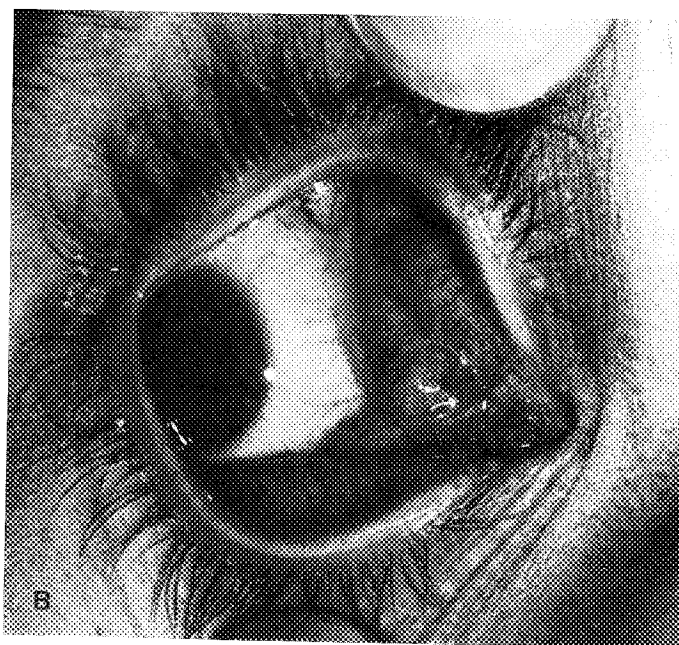

Figure 7. A and B, Lymphangioma involving the right superonasal orbit. Note the cystic conjunctival component.



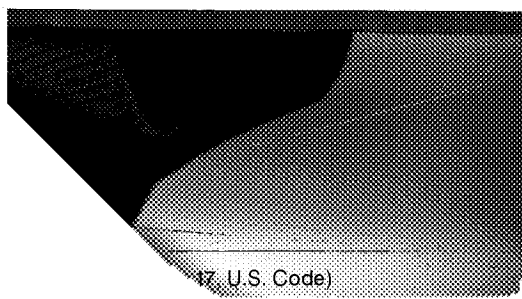

origin and perhaps is best referred to as vascular hamartoma.^{18,20,39} Lymphangiomas are characterized by slow, indolent growth with occasional, acute exacerbations secondary to hemorrhage. This tumor is very difficult to excise surgically, because it is not encapsulated, infiltrates normal tissues, and has a tendency to bleed profusely.²¹ Anterior debulking, with the help of a cutting cautery or carbon dioxide laser, or drainage of orbital hemorrhage, is indicated to correct severe cosmetic deformity and to prevent ocular dysfunction.²³ CT scanning is helpful in defining the posterior extent of these lesions and reveals their nonencapsulated, heterogeneous nature. Orbital lymphangiomas are often associated with venous dilations in the sinuses and oropharynx, which can result in nosebleeds.

MESENCHYMAL TUMORS

Rhabdomyosarcoma

Rhabdomyosarcoma is the most common childhood primary malignancy of the orbit. It usually presents as a rapidly evolving exophthalmos in children of approximately 7 years of age. The tumor most commonly involves the superior orbit (Fig. 8),¹⁹ and can erode through the orbital bones into the sinuses, causing nasal stuffiness and nosebleeds. CT scanning reveals a poorly defined mass of homogeneous density, occasionally with areas of bone destruction (Figs. 9 and 10). An incisional biopsy, generally through an anterior approach, is performed with expediency. This is followed by a full systemic work-up, including physical examina-

Figure 8. Rhabdomyosarcoma of the right superior orbit, resulting in rapidly evolving proptosis, with downward displacement of the right globe.



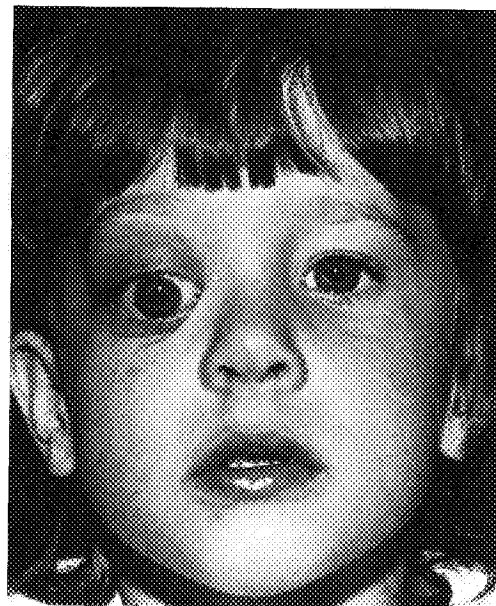

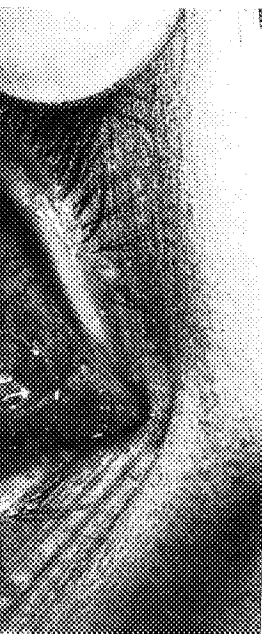

the right superonasal orbit. Note the

Figure 9. CT scan of rhabdomyosarcoma of the right orbit. Note the poorly defined mass filling the entire retrobulbar space.



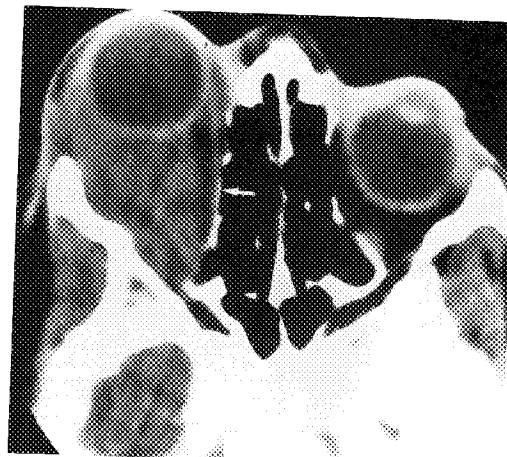

tion, chest radiograph, liver function tests, complete blood count, lumbar puncture, bone marrow biopsy, and skeletal radiographic survey.

Rhabdomyosarcoma can be of the embryonal, alveolar, botryoid, or pleomorphic type.²⁴ The embryonal form accounts for 80 per cent of pediatric cases and consists of loose fascicles of spindle cells, with eosinophilic cytoplasm. Trichrome stains can be helpful in demonstrating cross-striations of muscle filaments, and electron microscopy can demonstrate abortive sarcomeric organization with thick myosin and thin actin

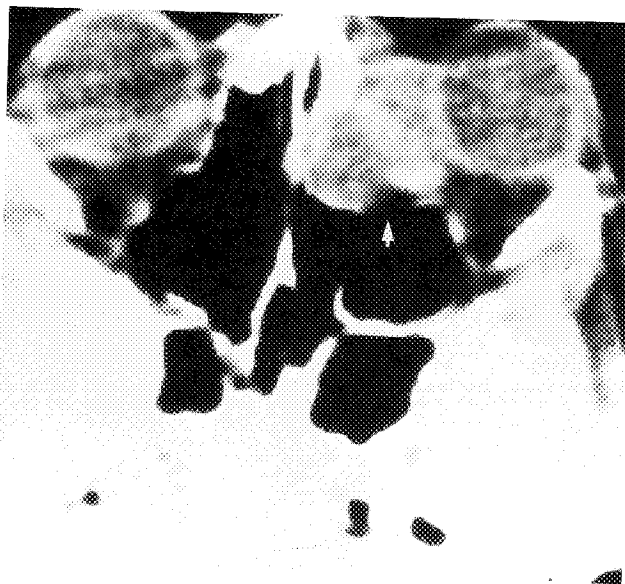

Figure 10. CT scan demonstrating destruction of the medial orbital wall and invasion of the ethmoid sinus by rhabdomyosarcoma.





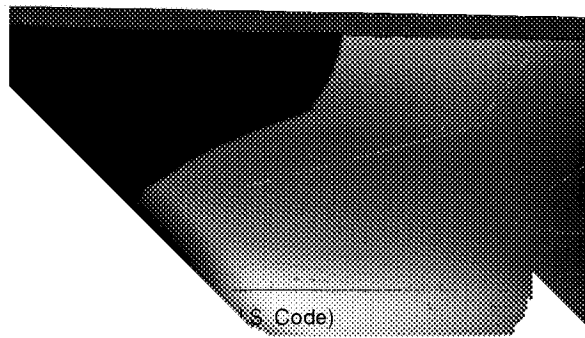

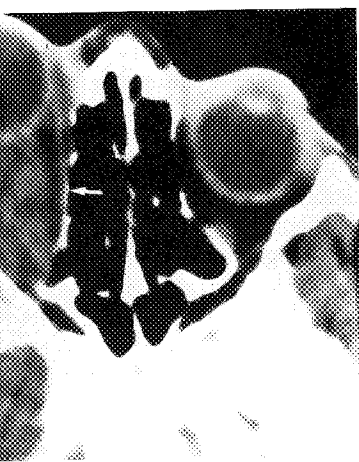

s, complete blood count, lum-
skeletal radiographic survey.
bryonal, alveolar, botryoid, or
m accounts for 80 per cent of
les of spindle cells, with eosino-
n be helpful in demonstrating
electron microscopy can demon-
with thick myosin and thin actin



on of the medial orbital wall and invasion

filament. The alveolar form consists of rhabdomyoblasts arranged in an alveolar pattern. It is the second most common histologic form and has a predilection for the inferior orbit.¹⁹ Once a definitive diagnosis is made, treatment consists of high-dose local radiation in the range of 5000 to 6000 rads. This is followed by systemic chemotherapy, including vincristine, adriamycin, and cyclophosphamide.⁶ Treatment is best performed at an appropriate pediatric oncologic center. Exenteration is reserved for the rare radioresistant and recurrent tumor. Survival is now over 70 per cent. The most recent statistics from the Intergroup Rhabdomyosarcoma Study Committee reveal a 3-year survival of 93 per cent for children with localized orbital rhabdomyosarcoma.³⁷

NEURAL TUMORS

Glioma

Gliomas, or juvenile pilocytic astrocytomas of the orbital optic nerve, present in preschool children with loss of vision, proptosis, papilledema, or optic atrophy and strabismus. The amount of proptosis can be minimal to massive, with an axial and downward displacement of the globe (Fig. 11). Twenty-five to 50 per cent of children with optic nerve gliomas have systemic neurofibromatosis.^{27,35} CT scanning demonstrates a fusiform enlargement of the optic nerve, and optic canal views can show a concentric enlargement of the optic canal (Fig. 12). Magnetic resonance imaging (MRI) may be helpful in delineating the posterior extent of the tumor.

Treatment of orbital gliomas is controversial; some claim it is a benign hamartoma and should be treated conservatively. However, others believe it is an aggressive neoplasm and should be totally excised.^{9,15,27,33} Wright and colleagues⁴⁰ have outlined the following schema for the management of optic nerve gliomas. If the tumor is re-

Figure 11. Axial and downward displacement of the left globe by an optic nerve glioma.



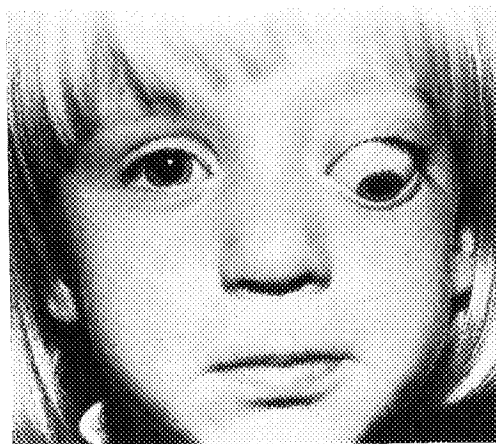

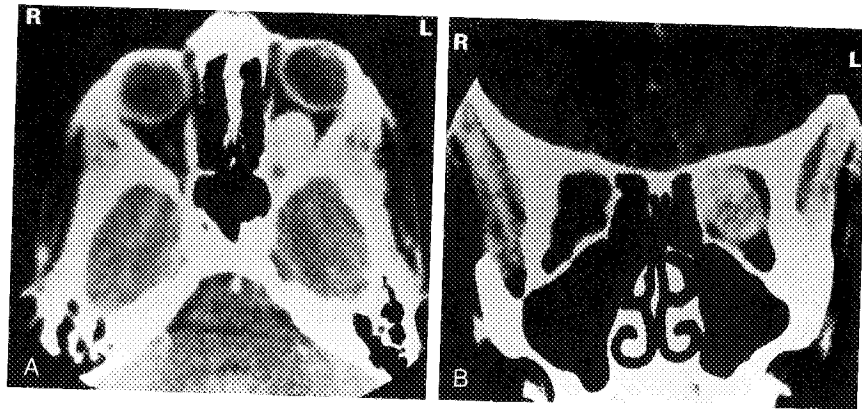

Figure 12. A and B, CT scan of an optic nerve glioma. Axial and coronal cuts demonstrate the fusiform enlargement of the optic nerve with a well-circumscribed homogeneous mass lesion.

stricted to the orbit, the vision is good, and there is minimal proptosis, then no treatment except careful observation, with periodic assessment of visual acuity, color vision, visual fields, and visual evoked response (VEP) is indicated. If vision is compromised, tumor growth is documented, and there is no involvement of the opposite optic nerve or chiasm, then surgical intervention should be contemplated. A combined neurosurgical and orbital approach allows visualization of the chiasm; and if it is not involved, the entire optic nerve, from the chiasm to the globe, can be removed. If chiasmal involvement is noted at the time of surgery, partial resection is performed for diagnosis and debulking.

Bilateral gliomas or those with chiasmal involvement are not treated surgically, with the exception of orbital resection for treatment of massive proptosis of blind, painful eyes or ventricular shunting for the relief of hydrocephalus. The efficacy of radiation therapy and chemotherapy for bilateral lesions is questionable.

Gliomas can grow within the optic nerve substance or they can grow circumferentially in a subdural location.^{19,34} Some assume a spindly, astrocytic pattern with eosinophilic inclusions called Rosenthal fibers; others are myxomatous with cystic areas that contribute to rapid tumor enlargement. Within the optic nerve, gliomas present with glial hypercellularity and disorderly arrangement. Reactive proliferation of adjacent arachnoidal cells can simulate a meningiomatous appearance and lead to errors on superficial biopsy.⁴

Neurofibromas

Neurofibromas can occur as solitary tumors or as a manifestation of systemic neurofibromatosis. In contrast to the solitary neurofibromas that occur past the second decade, the diffuse and plexiform lesions present in the early years. In the early stages, the plexiform neurofibromas present with ptosis and thickening, usually of the upper eyelid (Fig. 13). The tumor infiltrates all orbital tissues, making dissection difficult, if not impossible (Fig. 14).^{25,38,41} The globe itself, including the



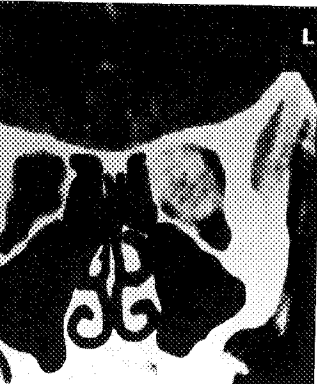

Figure 12. Axial and coronal cuts demonstrate well-circumscribed homogeneous

There is minimal proptosis, with periodic assessment and visual evoked response. Tumor growth is documented, tumor growth is documented opposite optic nerve or contemplated. A combined visualization of the chiasm; from the chiasm to the vent is noted at the time of diagnosis and debulking.

Orbital involvement are not a resection for treatment. Intracranial shunting for the tumor and chemotherapy and chemo-

substance or they can grow. Some assume a spindly, called Rosenthal fibers; contribute to rapid tumor growth. Tumor present with glial hyperplasia, proliferation of adjacent tissue appearance and

as a manifestation of solitary neurofibromas and plexiform lesions. The plexiform neurofibroma of the upper eyelid, making dissection difficult itself, including the

Figure 13. Plexiform neurofibroma presents with progressive exophthalmos and ptosis of the left upper lid.



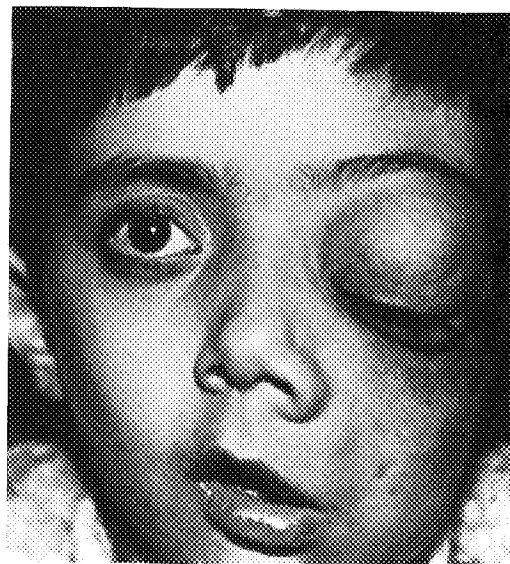

sclera, iris, ciliary body, cornea, and choroid, can be infiltrated, resulting in glaucoma and buphthalmos. The sphenoid bone may be partially defective, resulting in pulsating exophthalmos. Treatment of this tumor consists of multiple debulking procedures, which are often cosmetically unsatisfactory. Visual loss occurs as a result of occlusion amblyopia, orbital and ocular infiltration, and glaucoma. The tumor is composed of proliferating Schwann cells within their nerve sheaths, endoneural fibroblasts, and axons. Plexiform neurofibromas are diagnostic of neurofibromatosis. Other associated anomalies include cafe au lait spots, axillary freckling, fibroma molluscum, dysplasia of the orbital walls, congenital glaucoma, iris nodules, and optic nerve gliomas. The disease is inherited through an autosomal dominant gene with irregular penetrance.

Figure 14. CT scan of a neurofibroma with extensive involvement of the orbital tissue. Note dysplasia of the sphenoid bone with intracranial extension of tumor.



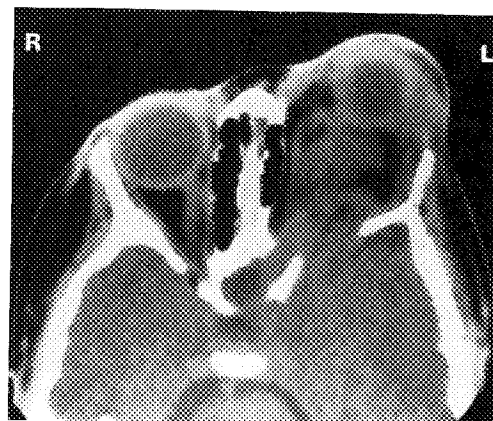

FIBRO-OSSEOUS TUMORS

There is a large group of loosely associated lesions of the orbit that are often grouped together under the heading of "fibro-osseous disorder." These include fibrous dysplasia, ossifying fibroma, lesions with giant cells (reparative granuloma, true giant-cell tumor, "brown" tumor of hyperparathyroidism) and osteoma.¹⁰ The etiology of these lesions is obscure; trauma, infection, and developmental defects have all been considered as possible causes. All of these lesions are characterized by the replacement of normal bony architecture with tissue composed of varying amounts of collagen, fibroblasts, and osteoid and giant cells in differing patterns.

Fibrous Dysplasia

This is probably the most frequently seen lesion of this group and develops almost exclusively in children during the first 2 decades of life.^{10,19,30} Two types of fibrous dysplasia have been described: polyostotic and monostotic. Polyostotic fibrous dysplasia (Albright's syndrome) consists of multiple bone involvement, abnormal skin pigmentation, and precocious puberty. The orbit is not generally involved in this systemic form of fibrous dysplasia. Monostotic fibrous dysplasia, on the other hand, occurs most often in the bones of the face and is the most common type seen in the orbit. Periorbital swelling or asymmetry are presenting signs of this lesion. The maxilla, sphenoid bone, or frontal bone are usually involved (Fig. 15). The radiographic appearance of this tumor is somewhat variable in that it depends upon the amount and distribution of osteoid matrix in the lesion. Generally, however, the radiographs in children with fibrous dysplasia show a sclerotic lesion with ground-glass appearance. Biopsy is usually necessary to confirm the diagnosis and to rule out a more aggressive lesion. On pathologic examination, the tissue shows bone trabeculae composed of woven bone within a fibrous stroma. This lesion is believed to represent an arrest in maturation of normal bone.¹⁹ These lesions will often grow rapidly during early life and then stabilize after puberty. Conservative management is the hallmark of treatment. Small, stable lesions without any cosmetic or functional deformity require only observation.¹⁰ Conservative surgical excision or sculpting has been the accepted treatment for lesions causing either cosmetic or functional (visual or sinonasal) symptoms. However, craniofacial surgeons have recently recommended radical excision of the diseased bone with immediate craniofacial reconstruction.³⁰ Radiation therapy does not appear to be efficacious, and has been implicated in the induction of malignant changes in fibrous dysplasia.

Ossifying Fibroma

This is often considered a variant of fibrous dysplasia. However, significant differences exist between these two lesions and warrant a separate category for each.^{19,28,32} Ossifying fibroma is often characterized by a more aggressive growth pattern, often presenting with significant proptosis. The radiographic appearance of this lesion is quite distinctive in that it is more demarcated from normal bone than is fibrous dysplasia. Ossifying fibroma has a sclerotic margin surrounding a less

ciated lesions of the orbit that reading of "fibro-osseous dis-ossifying fibroma, lesions with nt-cell tumor, "brown" tumor The etiology of these lesions is mental defects have all been e lesions are characterized by ture with tissue composed of and osteoid and giant cells in

seen lesion of this group and during the first 2 decades of have been described: polyos-ysplasia (Albright's syndrome) normal skin pigmentation, and rally involved in this systemic brous dysplasia, on the other e face and is the most common g or asymmetry are presenting bid bone, or frontal bone are hic appearance of this tumor is the amount and distribution of however, the radiographs in erotic lesion with ground-glass o confirm the diagnosis and to erologic examination, the tissue n bone within a fibrous stroma. rrest in maturation of normal idly during early life and then anagement is the hallmark of y cosmetic or functional defor-ervative surgical excision or ent for lesions causing either) symptoms. However, cranio- ded radical excision of the dis- l reconstruction.³⁰ Radiation and has been implicated in the s dysplasia.

f fibrous dysplasia. However, ese two lesions and warrant a ing fibroma is often character-, often presenting with signifi- nce of this lesion is quite dis- m normal bone than is fibrous tic margin surrounding a less

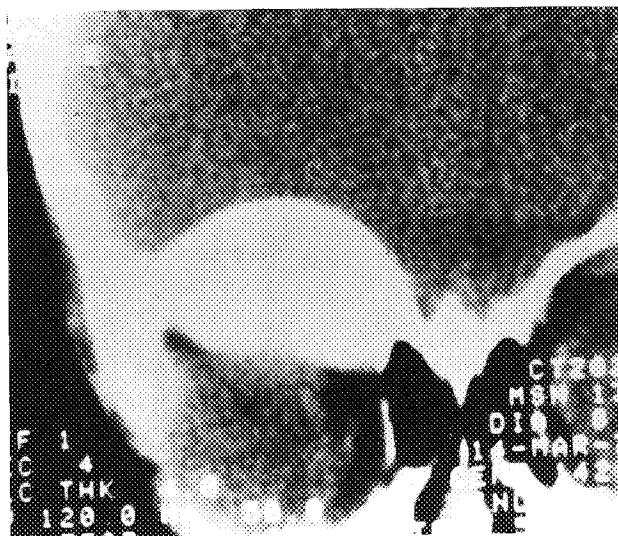

Figure 15. CT scan shows fibrous dysplasia of the right frontal bone resulting in sclerotic thickening of the orbital roof, resulting in proptosis and downward displacement of the globe.

radiodense center, which often contains foci of calcification. Because this is a more aggressive tumor, total surgical excision is the treatment of choice.^{28,32} The sharp demarcation that usually occurs between the ossifying fibroma and the surrounding normal bone makes total removal much more possible than in lesions of fibrous dysplasia. Pathologically, the ossifying fibroma consists of spicules of lamellar bone in a highly vascularized stroma. The spicules of bone are surrounded by osteoblasts and can be spheric in shape, thus resembling the psammoma bodies of meningioma.

Osteomas

These are uncommon, benign tumors of bone, occurring in the orbits of children. Radiologically, these lesions appear as well-circumscribed, extremely dense masses (Fig. 16). Simple surgical excision is the treatment of choice. Histopathologically, the osteoma is composed of compact bone without a fibrovascular stroma.

Giant-Cell Lesions

Lesions with giant cells include the giant-cell reparative granuloma, the true giant-cell tumor (rarely seen in children),¹¹ and the "brown" tumor of hyperparathyroidism. The radiographic appearance of these lesions is variable, depending upon the amount and configuration of matrix and osteoid. If a fibro-osseous lesion with giant cells is diagnosed, biochemical determinations (serum calcium, phosphorus, alkaline phosphatase, and parathormone) should be performed to rule out hyperparathyroidism as a cause.¹⁰ Regression of the bony lesion often occurs after treatment of the hyperparathyroidism. Other lesions that contain giant cells usually respond to simple surgical curettage.¹¹

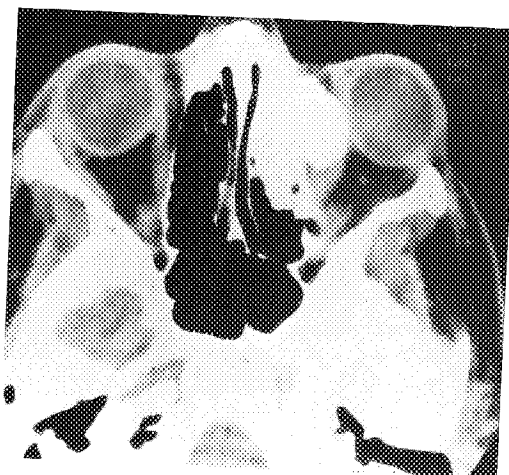

Figure 16. CT scan of an osteoma involving the ethmoid sinus, with extension into the medial orbital space.

METASTATIC ORBITAL TUMORS

The most common metastases to the orbit in the pediatric age group include neuroblastoma, Ewing's sarcoma, leukemia, medulloblastoma, and Wilms's tumor.

Neuroblastoma usually presents with ecchymotic unilateral or bilateral exophthalmos.¹⁹ Metastases to the orbit occur with widespread disease in the abdomen, mediastinum, or neck. Metastases are usually to the lateral orbit, with bony destruction of the lateral wall. Ewing's sarcoma



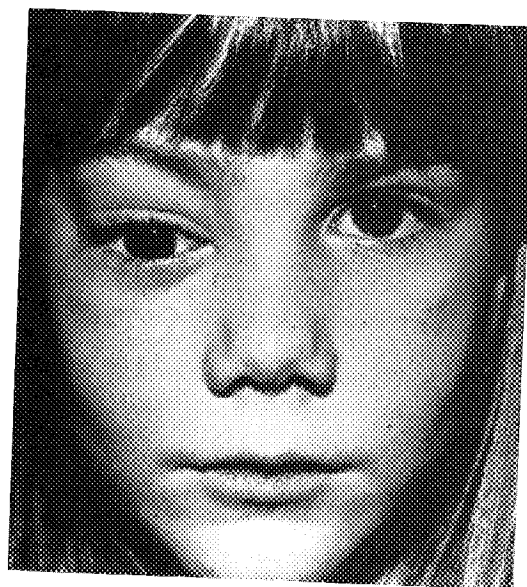

Figure 17. Granulocytic sarcoma initially presenting with a mass in the superior orbit, without any evidence of systemic disease. Note downward displacement of the globe.

Figure 16. CT scan of an osteoma involving the ethmoid sinus, with extension into the medial orbital space.

L TUMORS

bit in the pediatric age group leukemia, medulloblastoma,

echymotic unilateral or bilateral occur with widespread disease. Metastases are usually to the lateral wall. Ewing's sarcoma

can present similarly with abrupt hemorrhagic exophthalmos, usually in the second decade. The primary lesions present in the long limb bones, truncal bones, metatarsal bones, or ribs.

Leukemic infiltrates to the orbit occur more frequently in the pediatric, rather than the adult, age group. Granulocytic sarcoma can present as a mass of infiltrating leukemic cells, without involvement of the peripheral blood and bone marrow (Fig. 17).⁵ Clinically, this lesion has a greenish hue, and thus in the past has been referred to as a "chloroma." Histopathologically, this lesion is composed of immature cells, which stain positive for peroxidase granules by the Leder stain. Without treatment, overt leukemia develops within a period of 1 year. If chemotherapy is instituted prior to evidence of systemic disease, the prognosis is hopeful. When vision is acutely threatened or the orbital lesion is large, orbital radiotherapy can be efficacious.

CONCLUSION

The proper management of orbital tumors in children requires a knowledge of the lesions commonly seen in this area, in addition to the appropriate methods of investigation and treatment. A multidisciplinary approach, involving the otolaryngologist, ophthalmologist, radiologist, pathologist, and oncologist, is most beneficial in obtaining the desired results.

REFERENCES

1. Alkemade PPH: Congenital teratoma of the orbit. *Ophthalmologica* (Basel) 173:274-285, 1976
2. Brown BZ, Huffaker G: Local injection of steroids for juvenile hemangiomas which disturb the visual axis. *Ophthalmic Surg* 13:630-631, 1982
3. Chang DA, Dallow RL, Walton DS: Congenital orbital teratoma: Report of a case with visual preservation. *J Pediatr Ophthalmol Strabismus* 17:88-95, 1980
4. Cooling RJ, Wright JE: Arachnoid hyperplasia in optic nerve gliomas: Confusion with orbital meningiomas. *Br J Ophthalmol* 63:596, 1979
5. Davis JL, Parke DW II, Font RL: Granulocytic sarcoma of the orbit: A clinicopathologic study. *Ophthalmology* 92:1758-1762, 1985
6. Donaldson SS, Castro JR, Wilbur JR, Jesse RH: Rhabdomyosarcoma of head and neck in children. *Cancer* 36:26-35, 1973
7. Haik B: Advances in the surgical management of capillary hemangiomas. In Jakobiec FA, Sigelman J (eds): *Advanced Techniques in Ocular Surgery*. Philadelphia, WB Saunders, 1984, pp. 659-666
8. Haik B, Jakobiec FA, Ellsworth RM, et al: Capillary hemangioma of the lids and orbit. An analysis of the clinical pictures and therapeutic results in 101 cases. *Ophthalmology* 86:760-89, 1979
9. Hamilton AM, Garner A, Tripathi RC, et al: Malignant optic nerve glioma: Report of a case with electron microscopic study. *Br J Ophthalmol* 57:253-264, 1973
10. Handler SD, Raney RB: Management of neoplasms of the head and neck in children: I. Benign tumors. *Head Neck Surg* 3:395-405, 1981
11. Handler SD, Savino PJ, Peyster RC, Schatz NJ: Giant cell tumor of the ethmoid sinus. An unusual cause of proptosis in a child. *Otolaryngol Head Neck Surg* 90:513-515, 1982
12. Henderson JW: *Orbital Tumors*. Edition 2. New York, BC Decker (Thieme-Stratton), 1980
13. Hiles DA, Pilchard WA: Corticosteroid control of neonatal hemangiomas of the orbit and ocular adnexa. *Am J Ophthalmol* 70:1003-1008, 1971

Figure 17. Granulocytic sarcoma initially presenting with a mass in the superior orbit, without any evidence of systemic disease. Note downward displacement of the globe.

14. Howard GM: Cystic tumors. In Jones IS, Jakobiec FA (eds): *Diseases of the Orbit*. Hagerstown, Maryland, Harper & Row, 1979
15. Hoyt WF, Baghdassarian SA: Optic glioma of childhood. Natural history and rationale for conservative management. *Br J Ophthalmol* 53:793-798, 1969
16. Hoyt WF, Joe S: Congenital teratoid cyst of the orbit. *Arch Ophthalmol* 68:196-201, 1962
17. Ide CH, Davis WE, Black SPW: Orbital teratoma. *Arch Ophthalmol* 96:2093-2096, 1978
18. Iliff WJ, Green WR: Orbital lymphangiomas. *Ophthalmology* 86:914-929, 1979
19. Jakobiec FA: Orbit. In Spencer WH (ed): *Ophthalmic Pathology*. Philadelphia, WB Saunders, 1986
20. Jakobiec FA, Jones IS: Vascular tumors, malformations and degenerations. In Jones IS, Jakobiec FA (eds): *Diseases of the Orbit*. Hagerstown, Maryland, Harper & Row, 1979, pp. 269-308
21. Jones IS, Desjardins L: Management of orbital neurofibromatosis and lymphangiomas. In Jakobiec FA (ed): *Ocular and Adnexal Tumors*. Birmingham, Alabama, Aesculapius Publishing, 1978, pp. 735-740
22. Kennedy RE: Arterial embolization of orbital hemangiomas. *Trans Am Ophthalmol Soc* 76:266-277, 1978
23. Kennerdell JS, Maroon JC, Garrity JA, Abl AA: Surgical management of orbital lymphangioma with carbon dioxide laser. *Am J Ophthalmol* 102:308-314, 1986
24. Knowles DM, Jakobiec FA, Jones IS: Rhabdomyosarcoma. In Duane TD, Jaeger EA (eds): *Clinical Ophthalmology*. Philadelphia, Harper & Row, 1985
25. Kobryn JL, Blodi FC, Weingeist TA: Ocular and orbital manifestations of neurofibromatosis. *Surv Ophthalmol* 24:45-51, 1979
26. Kushner BJ: Intralesional corticosteroid injection for infantile adnexal hemangioma. *Am J Ophthalmol* 93:496-506, 1982
27. Lewis RA, Gerson LP, Axelson KA, et al: Von Recklinghausen neurofibromatosis. II. Incidence of optic gliomata. *Ophthalmology* 91:929-939, 1984
28. Margo CE, Ragsdale BD, Perman KI, et al: Psammomatoid (juvenile) ossifying fibroma of the orbit. *Ophthalmology* 92:150-159, 1985
29. Miller NR, Iliff WJ, Green WR: Evaluation and management of gliomas of the anterior visual pathways. *Brain* 97:743-754, 1974
30. Moore AT, Buncic JR, Munro IR: Fibrous dysplasia of the orbit in childhood. *Ophthalmology* 92:12-20, 1985
31. Robb RM: Refractive errors associated with hemangioma of the eyelids and orbit in infancy. *Am J Ophthalmol* 83:52-58, 1977
32. Shields JA, Peyster RC, Handler SD, et al: Massive juvenile ossifying fibroma of maxillary sinus with orbital involvement. *Br J Ophthalmol* 69:392-395, 1985
33. Spoor TC, Kennerdell JS, Martinez AJ, Zorub D: Malignant gliomas of the optic nerve pathways. *Am J Ophthalmol* 89:284-292, 1980
34. Stern J, DiGiacinto GV, Housepian EM: Neurofibromatosis and optic glioma: Clinical and morphological correlations. *Neurosurgery* 4:524-528, 1979
35. Stern J, Jakobiec FA, Housepian EM: The architecture of optic nerve gliomas with and without neurofibromatosis. *Arch Ophthalmol* 98:505-511, 1980
36. Waring GO, Roth AM, Rodrigues MM: Clinicopathologic correlation of microphthalmos with cyst. *Am J Ophthalmol* 82:714-721, 1976
37. Wharam M, Beltangady M, Hays D, et al: Localized orbital rhabdomyosarcomas. *Ophthalmology* 94:251-254, 1987
38. Woog JJ, Albert DM, Solt LC, et al: Neurofibromatosis of the eyelid and orbit. *Int Ophthalmol Clin* 22:157-187, 1982
39. Wright JE: Orbital vascular anomalies. *Trans Am Acad Ophthalmol Otolaryngol* 78:606-616, 1974
40. Wright JE, McDonald WI, Call NB: Management of optic nerve gliomas. *Br J Ophthalmol* 64:545-552, 1980
41. Zimmerman RA, Bilaniuk LT, Metzger RA, et al: Computed tomography of orbital facial neurofibromatosis. *Radiology* 146:113-116, 1983

135 Lankenau Medical Building
Lancaster and City Line Avenues
Philadelphia, Pennsylvania 19151