

NIH RELAIS Document Delivery

NIH-10091463

NIH -- W1 CL761

PAMELA GEHRON ROBEY
CSDB/NIDR/NIH Bldng 30 Rm 228
30 CONVENT DRIVE MSC 4320
BETHESDA, MD 20892

| | | |
|---------------------|--------------|---------------------|
| ATTN: | SUBMITTED: | 2001-12-14 11:04:50 |
| PHONE: 301-496-4563 | PRINTED: | 2001-12-18 07:51:02 |
| FAX: 301-402-0824 | REQUEST NO.: | NIH-10091463 |
| E-MAIL: | SENT VIA: | LOAN DOC 5296699 |

| NIH | Fiche to Paper | Journal |
|---------------------|--------------------------------------------------------------|---------|
| TITLE: | CLINICAL ORTHOPAEDICS AND RELATED RESEARCH | |
| PUBLISHER/PLACE: | J B Lippincott Philadelphia Pa | |
| VOLUME/ISSUE/PAGES: | 1996 Jan;(322):198-206 198-206 | |
| DATE: | 1996 | |
| AUTHOR OF ARTICLE: | Choong PF; Pritchard DJ; Rock MG; Sim FH; McLeod RA; Unni KK | |
| TITLE OF ARTICLE: | Low grade central osteogenic sarcoma. A long-term | |
| ISSN: | 0009-921X | |
| OTHER NOS/LETTERS: | Library reports holding volume or year 0075674 8542697 | |
| SOURCE: | PubMed | |
| CALL NUMBER: | W1 CL761 | |
| REQUESTER INFO: | AB424 | |
| DELIVERY: | E-mail: probey@DIR.NIDCR.NIH.GOV | |
| REPLY: | Mail: | |

NOTICE: THIS MATERIAL MAY BE PROTECTED BY COPYRIGHT LAW (TITLE 17, U.S. CODE)

-----National-Institutes-of-Health,-Bethesda,-MD-----

Low Grade Central Osteogenic Sarcoma

A Long-Term Followup of 20 Patients

Peter F. M. Choong, MD; Douglas J. Pritchard, MD*;
Michael G. Rock, MD*; Franklin H. Sim, MD*;
Richard A. McLeod, MD**; and Krishnan K. Unni, MBBS†*

Osteogenic sarcoma is a heterogeneous family of tumors that has a variable biologic behavior. Low grade central osteogenic sarcoma is an uncommon form that is characterized by a long premorbid history and is compatible with prolonged survival after treatment. Twenty cases of low grade central osteosarcoma with long-term followup (16 [2.5-48] years) were studied retrospectively. The age distribution was broad (range, 15-83 years). All tumors arose in the lower limb. The primary symptom was pain; mean duration was 44 months (range, 1-180 months). A diagnosis of low grade central osteosarcoma was made primarily for 11 patients. For 9 others, fibrous dysplasia (3), nonossifying fibroma (2), fibroma (1), chondromyxoid fibroma (1), chondrosarcoma (1), and simple bone cyst (1) were diagnosed initially. Intralesional surgery was associated with recurrence in every case. Radical margins were not associated with local recurrence. Four recurrences were higher grade and 1 was dedifferentiated. Three of 4 patients with

metastases died of their disease. Five- and 10-year survival was 90% and 85%, respectively. Histology and radiology are complementary for confirming the diagnosis. Low grade central osteosarcoma seems to be controllable by surgery alone if at least wide margins are used.

Osteosarcoma classically is regarded as a high grade malignancy of which several histologic types (osteoblastic, chondroblastic, and fibroblastic) can be distinguished from their dominant matrix patterns. Subtypes also have been recognized, including malignant fibrous histiocytoma-like,¹ telangiectatic,¹⁴ and giant cell-rich¹⁶ variants. However, there is a well-differentiated variant, termed low grade central osteosarcoma, that often is mistaken for a benign fibrous lesion and that is attended by a more favorable survival than conventional osteosarcoma.^{13,21} Only a few individual cases of this rare primary tumor have been described.^{2,9,19,20,23}

This study updates followup information on 20 examples of low grade osteosarcoma in patients from 1 institution.

STUDY GROUP AND METHODS

From 1919 to 1994, 20 patients with low grade osteosarcoma either were referred to the Mayo

From Departments of *Orthopedics, **Radiology, and †Pathology, Mayo Clinic, Rochester, MN.

Reprint requests to D. J. Pritchard, MD, Department of Orthopedics, Mayo Clinic, Rochester, MN 55904.

Received: February 6, 1995.

Revised: April 25, 1995.

Accepted: June 2, 1995.

MD*;
 *;
 MBBS†

disease. Five- and 10-
 and 85%, respectively.
 y are complementary
 nosis. Low grade cen-
 s to be controllable by
 wide margins are used.

ly is regarded as a high
 which several histologic
 ondroblastic, and fit-
 tinguished from their
 ns. Subtypes also have
 ling malignant fibrous
 ngiectatic,¹⁴ and giant
 wever, there is a well-
 termed low grade cen-
 often is mistaken for a
 d that is attended by a
 l than conventional os-
 a few individual cases
 tumor have been de-

followup information
 w grade osteosarcoma
 tution.

METHODS

patients with low grade
 e referred to the Mayo

Clinic for diagnosis and management of their pri-
 mary tumor, or presented after local recurrence
 was detected following an earlier procedure in
 which the diagnosis of low grade central os-
 teosarcoma was not recognized (Table 1). The
 histologic slides (stain, hematoxylin and eosin)
 were reviewed for all 20 cases and the diagnosis
 confirmed. The clinical records of all patients
 were available for review. Data pertaining to 15
 of these patients have been described in an earlier
 report.¹³ The total number of patients in the Mayo
 Clinic files with osteosarcoma during the same
 period as these patients was 1649.

There was an equal number of men and
 women. The peak incidence occurred during the
 third decade (range, 15-83 years). The majority
 presented with spontaneous onset of pain; the
 mean duration of symptoms was 44 months
 (range, 1-180 months). All tumors arose in the
 lower extremity, and most were about the knee.
 One arose at the ankle and another at the hip.
 The mean tumor size was 7.5 cm (range, 3.5-13
 cm) as recorded from radiographs or from
 pathologic specimens. No record of size was
 noted for 3 patients.

The tumors were clinically staged (Table 2) ac-
 cording to the criteria proposed by Enneking,⁶ and
 of the 20 tumors, 16 were Stage IA (low grade in-
 tracompartmental) at presentation, and 4 were
 Stage IB (low grade extracompartmental). Eleven
 patients had surgery for their primary tumor done at
 the Mayo Clinic (4 intralesional, 1 marginal, 2
 wide, and 4 radical margin); 3 patients had radio-
 therapy, and 8 had surgery done elsewhere (8 in-
 tralesional). One patient referred to the Mayo clinic
 refused surgery and was treated with radiotherapy
 only. No patient received chemotherapy.

There were 14 local recurrences. Low grade
 central osteosarcoma was diagnosed in 6 pa-
 tients (1 at Mayo, 5 outside) after a recurrence
 developed. All 14 local recurrences were treated
 at the Mayo Clinic, and all except 1 were treated
 with amputation. The 1 patient who did not have
 amputation for local recurrence was treated with
 a wide resection followed by reconstruction
 with an intercalated allograft. In 4 patients, con-
 firmed distant metastases developed; one patient
 who died without treatment of his primary tumor
 was presumed to have succumbed to metastatic
 disease.

TABLE 1. Clinical Data on 20 Patients With Low Grade Central Osteogenic Sarcoma

| Case | Age/Gender | Site | Presentation | Duration of Symptoms (months) | Size (cm) |
|------|------------|---------------------------|---------------------|-------------------------------|-----------|
| 1 | 23/Male | Femur/epiphysis/distal | Pain, mass | 84 | ? |
| 2 | 42/Male | Femur/epiphysis/distal | Pain | 30 | ? |
| 3 | 29/Female | Femur/epiphysis/distal | Pain | 12 | 5 |
| 4 | 28/Male | Femur/greater trochanter | Pain | 4 | 7 |
| 5 | 62/Female | Tibia/metaphysis/proximal | Mass | 180 | 7 |
| 6 | 24/Male | Femur/epiphysis/distal | Pain | 0 | ? |
| 7 | 28/Male | Femur/epiphysis/distal | Pathologic fracture | 0 | 5 |
| 8 | 24/Male | Tibia/metaphysis/proximal | Pain | 60 | 10 |
| 9 | 20/Female | Tibia/metaphysis/proximal | Pain | 0 | 9 |
| 10 | 23/Female | Femur/epiphysis/distal | Pain | 12 | 6 |
| 11 | 52/Male | Tibia/metaphysis/proximal | Pain | 0 | 0 |
| 12 | 83/Female | Fibula/epiphysis/distal | Mass | 36 | 4 |
| 13 | 25/Female | Femur/epiphysis/distal | Pain | 0 | 3.5 |
| 14 | 15/Male | Tibia/metaphysis/distal | Pain | 1 | 12 |
| 15 | 64/Female | Tibia/metaphysis/proximal | Pain | 18 | 10 |
| 16 | 16/Female | Femur/metaphysis/distal | Pain | 0 | 6 |
| 17 | 28/Male | Femur/metaphysis/distal | Pathologic fracture | 0 | 4 |
| 18 | 30/Female | Femur/metaphysis/distal | Pain | 36 | 13 |
| 19 | 25/Male | Femur/metaphysis/distal | Pain | 12 | 8 |
| 20 | 23/Female | Tibia/metaphysis/distal | Pain | 84 | 11 |

TABLE 2. Treatment and Local Recurrence

| Case | Stage | Index Surgery | Adjuvant Treatment | Recurrence (months) | Treatment of Recurrence |
|------|-------|----------------------------------|--------------------|---------------------|-------------------------|
| 1 | IB | Curettage and bone graft | None | Yes/27 | Amputation |
| 2 | IA | None | Radiotherapy | | |
| 3 | IB | Curettage and bone graft | Radiotherapy | Yes/135 | Amputation |
| 4 | IA | Curettage and bone graft | None | Yes/3 | Disarticulation |
| 5 | IB | Marginal excision and bone graft | None | Yes/135 | Amputation |
| 6 | IA | Curettage and bone graft | None | Yes/168 | Amputation |
| 7 | IB | Curettage and bone graft | None | Yes/78 | Amputation |
| 8 | IA | Curettage and bone graft | Radiotherapy | Yes/6 | Amputation |
| 9 | IA | Intralesional amputation | None | Yes/11 | Amputation |
| 10 | IA | Curettage and bone graft | Radiotherapy | Yes | Amputation |
| 11 | IA | Curettage and bone graft | None | Yes | Amputation |
| 12 | IA | Curettage and bone graft | None | Yes/132 | Amputation |
| 13 | IA | Wide excision | None | No | |
| 14 | IA | Radical amputation | None | No | |
| 15 | IA | Radical amputation | None | No | |
| 16 | IA | Curettage and bone graft | None | Yes/13 | Amputation |
| 17 | IA | Curettage and bone graft | None | Yes/54 | Limb salvage |
| 18 | IA | Radical amputation | None | No | |
| 19 | IA | Wide excision | None | Yes/22 | Amputation |
| 20 | IA | Radical amputation | None | No | |

The median followup after surgery was 14.4 years (range, 2.4–48.1 years) (Table 3). At last followup, 4 were dead with no evidence of disease, 4 had died from disease, and 12 were alive with no evidence of disease. Of the 12 patients who were living, followup of 1 patient (80 months) occurred on a regular basis, whereas information regarding the remaining 11 was obtained from the Mayo Clinic Tumor Registry, which provides a yearly update of all patients treated for sarcoma at this institution. Specific questionnaires pertaining to the patient's health, cancer status, and any treatment or complications are forwarded to the patient, and followup telephone calls are made to the patient or letters are sent to the patient's local doctor if a reply is not received within a certain period. No patients were lost to followup.

Statistics

Differences between categories were analyzed using contingency tables (Table 4). Differences between continuous variables were analyzed using the Mann-Whitney test for nonparametric groups. Overall survival was calculated from the time of diagnosis to death from tumor. Deaths from causes other than tumor were not included

in the study. A probability <0.05 was regarded as significant.

RESULTS

Primary diagnoses of osteosarcoma were made for 11 patients (9 at Mayo, 2 outside) and chondrosarcoma for 1 patient (outside); the original diagnosis for 8 patients was of benign processes: 2 nonossifying fibromas (both outside), 3 fibrous dysplasia (2 Mayo, 1 outside), 1 fibroma (Mayo), 1 chondromyxoid fibroma (outside), 1 simple cyst (outside).

Radiographic Appearance

The radiographic features of low grade central osteosarcoma are variable. They are usually large medullary tumors in the end of a long bone. Trabeculation was a common finding, and involved part or all the tumor (Fig 1A). Sclerosis was seen in almost all cases, and when it involved the rim of the tumor, it varied in thickness (Fig 1B). Periosteal new bone formation and soft tissue

TABLE 3. Followup and Clinical Outcome

| Treatment of Recurrence | Case | Metastasis | Followup (months) | Status at Followup |
|-------------------------|------|---------------|-------------------|-------------------------------|
| Amputation | 1 | | 316 | Dead, no evidence of disease |
| | 2 | | 42 | Dead with disease |
| Amputation | 3 | | 577 | Dead, no evidence of disease |
| Disarticulation | 4 | | 29 | Dead, no evidence of disease |
| Amputation | 5 | | 259 | Dead, no evidence of disease |
| Amputation | 6 | Pelvic nodes | 237 | Dead with disease |
| Amputation | 7 | | 171 | Alive, no evidence of disease |
| Amputation | 8 | | 153 | Alive, no evidence of disease |
| Amputation | 9 | Ilium, pubis | 153 | Alive, no evidence of disease |
| Amputation | 10 | | 242 | Alive, no evidence of disease |
| Amputation | 11 | | 251 | Alive, no evidence of disease |
| Amputation | 12 | | 175 | Alive, no evidence of disease |
| Amputation | 13 | | 223 | Alive, no evidence of disease |
| | 14 | | 107 | Alive, no evidence of disease |
| | 15 | Pulmonary | 135 | Dead with disease |
| | 16 | | 213 | Alive, no evidence of disease |
| Amputation | 17 | | 187 | Alive, no evidence of disease |
| Limb salvage | 18 | | 164 | Alive, no evidence of disease |
| | 19 | Base of skull | 69 | Dead with disease |
| Amputation | 20 | | 80 | Alive, no evidence of disease |

5 was regarded as

osarcoma were
Mayo, 2 outside)
patient (outside);
patients was of
ifying fibromas
plasia (2 Mayo,
vo), 1 chondro-
1 simple cyst

low grade cen-
e. They are usu-
in the end of a
was a common
or all the tumor
in almost all
the rim of the tu-
(Fig 1B). Pe-
and soft tissue

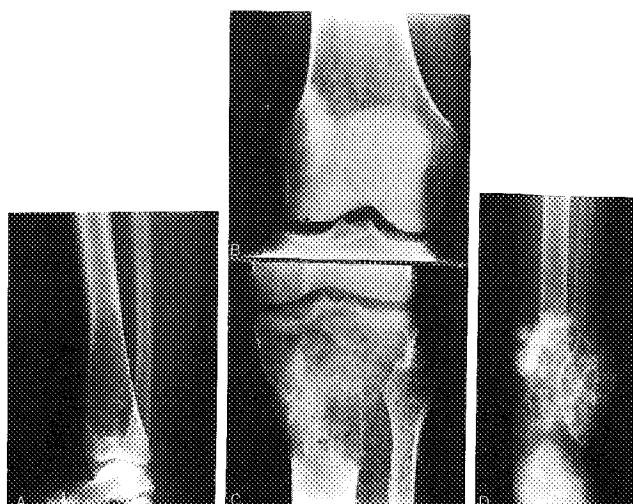

Fig 1A-D. (A) A 23-year-old woman presented with a 7-year history of lower leg pain. Note intramedullary location and trabeculated character of tumor. Her initial clinical diagnosis was fibrous dysplasia, but a biopsy specimen showed low grade central osteogenic sarcoma. She had below knee amputation and is alive and disease free 6.7 years after surgery. (B) A 25-year-old woman presented with sudden onset of knee pain. Radiographs showed an eccentric lesion with a thickened rim of peritumoral sclerosis in the lateral femoral condyle. She had wide excision of the tumor and remains disease free 18.5 years after surgery. (C) A 52-year-old man presented with a short history of tibial pain. Radiographs showed a

mixed lytic and sclerotic lesion in the meta-epiphyseal region of the tibia. Initial diagnosis was chondromyxoid fibroma. He was treated with curettage and bone grafting, but the lesion recurred. Review of the initial histology and that of the recurrence showed low grade central osteosarcoma. He had an above knee amputation and is alive without disease after 20 years. (D) An 83-year-old patient presented with a 3-year history of a mass and discomfort about the ankle. Radiographs showed an aggressive process involving the fibula and tibia. Note the destruction of the fibula with a prominent sunburst-like periosteal reaction, and the calcified lobulated soft tissue extension medial to the tibia. This patient was first treated with an intralesional excision elsewhere before a local recurrence developed that was treated with a below-knee amputation. She remains disease free 14.8 years after surgery.

TABLE 4. Host and Tumor Variables Related to Local Recurrence*

| Variable | Local recurrence | | P Value |
|----------------------|------------------|-------------|---------|
| | Yes | No | |
| Number | 14 | 5 | |
| Mean age (year) | 33 (16-83) | 31 (15-64) | |
| Gender | | | |
| Male | 8 | 1 | 0.2 |
| Female | 6 | 4 | |
| Mean size (range) cm | 6.4 (4-10) | 10 (3.5-13) | 0.06 |
| Location | | | |
| Upper leg | 9 | 2 | 0.4 |
| Lower leg | 5 | 3 | |
| Proximal | 5 | 1 | 0.5 |
| Distal | 9 | 4 | |
| Stage | | | |
| IA | 8 | 5 | 0.08 |
| IB | 6 | 0 | |
| Margin | | | |
| Intralesional | 12 | 0 | 0.0009 |
| Marginal | 1 | 0 | |
| Wide | 1 | 1 | |
| Radical | 0 | 4 | |

* Data for 19 patients. One patient was excluded because no surgical treatment was given.

extension usually were absent, although more aggressive behavior sometimes was characterized by breaching of the cortex and periosteal reaction with new bone oriented parallel to the cortex or in a sunburst pattern (Fig 1C). Occasionally, areas of dense mineralization and lobulation also could be observed within the tumor (Fig 1D). Extracompartmental extension, if present, was recognized by ill-defined soft tissue opacities opposite areas of cortical irregularity. Pathologic fracture was observed in 2 cases.

Macroscopic Appearance

The macroscopic appearance was consistent with a slowly growing lesion, a large well-demarcated mass with associated expansion or erosion of the adjacent endosteum. In 6 cases, the tumor had breached the cortex and had infiltrated the overlying soft tissue. The tumor was of a firm gritty consistency and lacked the fish-flesh appearance of a high grade sarcoma.

Microscopic Appearance

In general, the histology of low grade central osteosarcomas was characterized by populations of spindle-shaped cells arranged in interlacing bundles or a herringbone pattern (Fig 2A) and whose nuclei were minimally hyperchromatic and irregular in shape or size, and showed scattered but scarce mitotic figures (Fig 2B). The matrix often consisted of bundles of collagen fibers separating groups of neoplastic cells. Seams of tumor osteoid were evident, although the amount was variable (Fig 2C). The key differentiating factor for low grade central osteogenic sarcoma from benign conditions such as fibrous dysplasia was a permeative character to the sheets of tumor cells that in some areas appeared to surround bony trabeculae or permeated marrow fat (Fig 2D). Rarely, the tumor destroyed the cortex to invade soft tissues.

Local Recurrence

Local recurrence rate of 35.4% after surgery. The patients who had local recurrence consisted of 3 patients who had local recurrence despite the use of adjunctive techniques. The mean time to local recurrence was 1.5 years. The only patient who had local recurrence (6 months) was the patient who had local recurrence (6 months).

There were no significant differences in the primary tumor size, location, and local recurrence rate between the two groups.

Value

0.2

0.06

0.4

0.5

0.08

0.0009

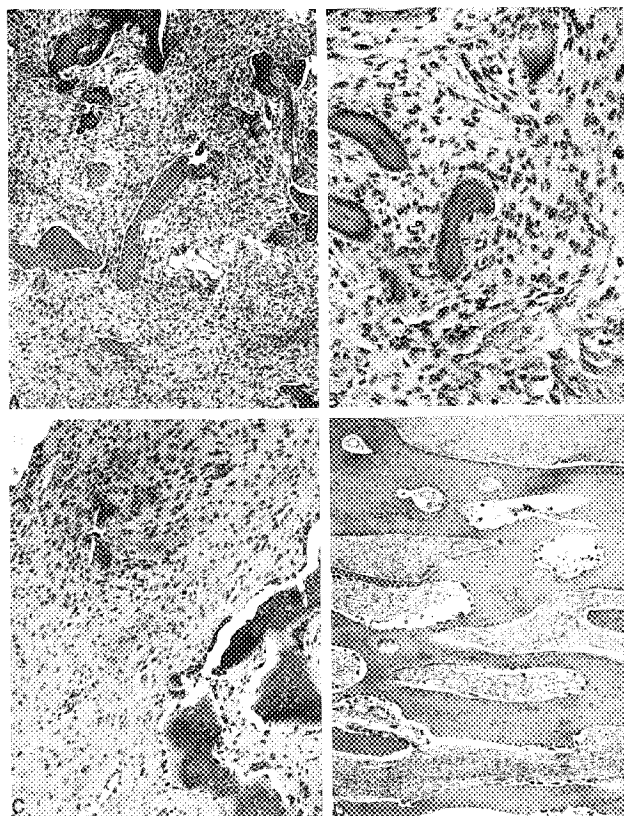

Fig 2A-D. Low grade central osteogenic sarcoma is characterised by (A) interlacing sheets of spindle-shaped cells (stain, hematoxylin and eosin; original magnification, $\times 160$), (B) with nuclei that are minimally irregular in shape and size, scarce mitoses (stain, hematoxylin and eosin; original magnification, $\times 250$), and (C) variable amounts of osteoid seams (stain, hematoxylin and eosin; original magnification, $\times 160$). (D) The key differentiating feature of low grade central osteosarcoma from other apparently benign lesions is the marrow permeation of spindle cells between the trabeculae.

low grade cen-
characterized by
shaped cells
cles or a her-
nd whose nu-
chromatic and
d showed scat-
ures (Fig 2B).
of bundles of
roups of neo-
r osteoid were
t was variable
ting factor for
sarcoma from
fibrous dyspla-
character to the
some areas ap-
eculae or per-
). Rarely, the
to invade soft

Local Recurrence

Local recurrence developed at a median time of 35.4 months (range, 3–168 months) after surgery. No tumors treated with radical margins recurred. Intralesional surgery that consisted of curettage and bone grafting was associated with recurrence in every case. In all 3 patients who received radiotherapy as an adjunct to intralesional surgery, local recurrence developed. The radiation protocol and technique differed in each case (treatment years, 1925, 1966, 1973). One patient who only received radiotherapy for his tumor was not included in the analysis of local recurrence (treatment year, 1920).

There were trends suggesting that extra-compartmental or smaller primary tumors were more likely to recur. Gender and primary tumor location did not correlate with local recurrence.

Of the 14 local recurrences, 4 recurred with a higher grade and 1 dedifferentiated; the remainder retained the histologic appearances of their parent tumor.

Metastasis

Four patients had confirmed metastases (2 osseous, 1 lymph node, 1 pulmonary). These developed 17, 50, 97, and 236 months after diagnosis. Two metastases occurred after high grade local recurrences developed; a third patient did not have a local recurrence before metastases developed. These 3 patients died from their disease. In a fourth patient, a distant metastasis developed in the ilium, which was treated successfully with a hindquarter amputation. This had been the donor site of initial bone graft, and therefore local contamination also was considered a possibility, in addition to metastasis. A fifth

patient had refused surgical treatment of his primary lesion and died 42 months later. No autopsy or staging studies were done on this patient to confirm metastasis, although this was assumed to be the cause.

The 5- and 10-year survival rates were 90% and 85%, respectively (Fig 3).

DISCUSSION

Osteosarcoma is a heterogeneous family of tumors consisting of osteoblastic, chondroblastic, myofibroblastic, and fibrohistiocytic cell populations.^{4,8} Low grade central osteosarcoma appears to be a distinct member of this group which is characterized by a more favorable clinical outcome than conventional osteosarcoma. Various studies have alluded to such an entity by showing a better prognosis for those tumors designated as being Grade I, even though different criteria for grading were used and specific attempts to differentiate histologic subtypes were not made.^{3,18} In contrast, several authors have recommended that osteosarcoma should be regarded as a high grade neo-

plasm,^{7,15,17} some believing that histologic grade was an unreliable prognostic variable in this tumor.⁷ However, the long survival reported in the present series together with evidence of minimal cytological atypia in these tumors supports the notion of a histologically low grade variant of osteosarcoma with a clinical behavior that is commensurate with this grade.

An early report from this institution first recognized the existence of an intramedullary osteogenic sarcoma that was so well differentiated as to be confused with benign processes.²¹ Since that time, other sporadic reports have enhanced existing knowledge regarding this rare variant.^{2,5,8,9,13,19,20,23} Low grade central osteogenic sarcoma represents <2% of all osteosarcomas.⁴ It differs from conventional osteosarcoma by the older age at onset and the equality at which both genders are afflicted. There was a predisposition for it to arise at the ends of long bones; none of the 20 patients from the Mayo Clinic in this series showing involvement of a flat bone as the primary site. Like conventional osteosarcoma, the femur and tibia were the most common sites. Unlike the more aggressive conventional lesions, a prolonged premorbid history of pain was typical of this tumor, with a mean symptom duration of 4 years in the authors' series, extending up to 15 years. Tumors may also present as a mass, although this was uncommon in the authors' patients.

The variable and bland-appearing radiologic features of this condition are potential sources for misdiagnosis. As a result, an initial diagnosis of a benign process was made in 2 of 12 patients seen at this institution, and 5 of 8 patients diagnosed elsewhere. Trabeculation and sclerosis were common findings which reflect the indolent nature of this tumor, and which may lead to a benign diagnosis in the first instance. The extension into the epiphysis may confuse low grade central osteosarcomas with benign processes such as giant cell tumors, aneurysmal bone cysts, simple bone cysts, fibrous dysplasia, nonossifying fibroma, and even chondromyxoid fibroma. In most

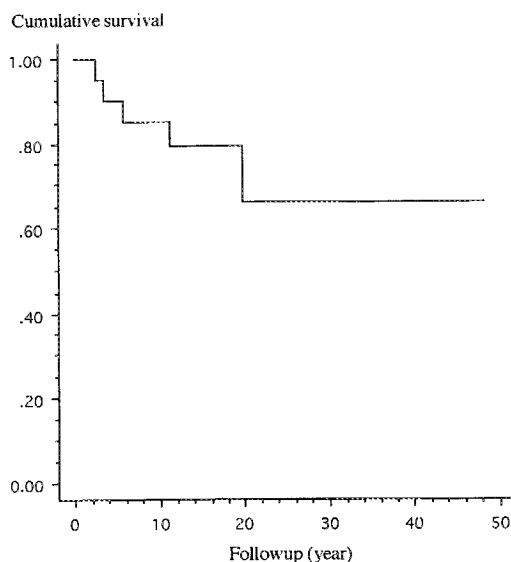

Fig 3. Kaplan-Meier curve for overall survival.

cases, it
show pe
soft tiss
as perio
suspicio

The
Fibrous
in 3 pa
suggest
are incor
osteosar
ation of
structur
ing low
plasia. T
grade of
to be rel
coma ha
of fibre
Nonossi
nosis of
appear
coma m
ation fr
the pres
of cyto
and the
excludes
broma¹⁰
was ma
the obse
gled wi
tion and
fusing.
cell stre
ographic
rect the
The his
can rea
low gra
Local
grade co
most all
margin
ing an a
be achie
initial d
the diff

that histologic
ostic variable
g survival re-
ther with evi-
typia in these
f a histologi-
sarcoma with
ommensurate

stitution first
ntramedullary
well differen-
benign pro-
sporadic re-
g knowledge
13,19,20,23 Low
ma represents
differs from
ne older age at
both genders
position for it
s; none of the
c in this series
one as the pri-
osteosarcoma,
most common
sive conven-
morbid history
r, with a mean
n the authors'
. Tumors may
n this was un-

bearing radio-
are potential
result, an initial
is made in 2 of
on, and 5 of 8
Trabeculation
ings which re-
is tumor, and
agnosis in the
the epiphysis
osteosarcomas
giant cell tu-
simple bone
fying fibroma,
oma. In most

cases, however, at least a small region will show poor margination, breach of the cortex, soft tissue shadows, and calcification, as well as periosteal reaction that should strengthen a suspicion of malignancy.

The histologic diagnosis can be difficult. Fibrous dysplasia was the original diagnosis in 3 patients in this series. If the histology suggests fibrous dysplasia but the radiographs are inconsistent with that diagnosis, low grade osteosarcoma should be considered. Permeation of marrow fat and other preexisting structures is the most helpful feature separating low grade osteosarcoma from fibrous dysplasia. The subtle cytologic atypia seen in low grade central osteosarcoma is too subjective to be reliable. The neoplastic cells in osteosarcoma have long spindly nuclei whereas those of fibrous dysplasia are plump and short. Nonossifying fibroma¹¹ was the initial diagnosis for 3 patients, and the radiologic appearance of low grade central osteosarcoma may be so similar as to make differentiation from the former difficult. In this case, the presence of bone formation, the absence of cytoplasmic deposition of hemosiderin, and the absence of lipid-laden cells helped to exclude this diagnosis. Chondromyxoid fibroma¹⁰ was another primary diagnosis that was made. The radiographic appearance and the observation of fibrous bundles intermingled with areas of cartilaginous differentiation and myxoid degeneration may be confusing. The presence of a dominant spindle cell stroma, synthesis of osteoid, and radiographic evidence of destruction should direct the diagnosis toward one of malignancy. The histologic features of giant cell tumor¹² can readily differentiate this diagnosis from low grade central osteosarcoma.

Local recurrence was a key feature of low grade central osteosarcoma. This was, in almost all cases, a result of inadequate surgical margins and highlights the necessity of making an accurate diagnosis if local control is to be achieved. The high number of incorrect initial diagnoses (9 of 20 patients) reiterates the difficulty that may be encountered in

reaching the true diagnosis. Sundaram et al²⁰ reported a similar result after curettage of low grade central osteosarcoma, and the excellent result after amputation for local recurrence. Although amputation successfully controlled primary and recurrent tumors in the authors' patients, the availability of modern imaging modalities and current reconstructive techniques should make limb salvage surgery a definite option in patients with this condition. Unlike most sarcomatous lesions, local recurrence after intralesional surgery of low grade central osteosarcoma was delayed a median period of 3 years, and for 1 patient as long as 14 years. This reflects the rather indolent nature of low grade central osteosarcoma and suggests that even with inadequate treatment long disease-free survival is possible.

The indolent nature of this neoplasm and its salvageability after recurrence, however, does not justify intralesional surgery of the primary tumor because recurrences may exhibit a higher grade or be dedifferentiated. Iemoto et al⁹ described the first reported case of low grade central osteosarcoma with foci of dedifferentiation at initial presentation. The patient died from disseminated metastases, and the microscopic appearance of these metastases was identical to the anaplastic histology of the original tumor. For parosteal osteogenic sarcoma, which is histologically similar to low grade central osteosarcoma and which also has a more favorable survival than conventional osteogenic sarcoma, dedifferentiation has been shown to be a negative prognostic factor.²² The deaths of 2 of the authors' patients from metastasis after local recurrence and the experience of Iemoto et al⁹ and Wold et al²² underscore the attendant risks of high grade osteosarcomas developing from local recurrence. Although surgery alone appears effective for this variant of osteosarcoma, patients in whom higher grade local recurrences or dedifferentiated lesions develop, may represent a high risk group and, as such, may qualify as candidates for adjuvant chemotherapy.

Low grade central osteosarcoma is a distinct variety of osteosarcoma that is eminently treatable by surgery with wide margins alone. Good local control is associated with an excellent long-term survival. Confusion with benign processes in bone often leads to local recurrence because of inadequate surgical margins. Histology and radiology are complementary for confirming the diagnosis, although the diagnosis must be sought. Dedifferentiation is an uncommon but potentially fatal sequel to local recurrence. Late metastases can occur and the continued decline in survival even after 10 years suggests that long-term followup is important to determine survival rates.

References

1. Ballance WA, Medelsohn G, Carter JR, et al: Osteogenic sarcoma: Malignant fibrous histiocytoma subtype. *Cancer* 62:763-771, 1988.
2. Campanacci M, Bertoni F, Capanna R, Cervellati C: Central osteosarcoma of low grade malignancy. *Ital J Orthop Traumatol* 7:71-78, 1981.
3. Dahlin DC, Coventry MB: Osteogenic sarcoma—A study of 600 cases. *J Bone Joint Surg* 49A: 101-110, 1967.
4. Dahlin DC, Unni K: Osteosarcoma. Springfield, IL, Charles C Thomas 261-273, 1978.
5. Ellis JH, Siegel CL, Martel W, et al: Radiologic features of well-differentiated osteosarcoma. *AJR* 151: 739-742, 1988.
6. Enneking WF: A system of staging musculoskeletal neoplasms. *Clin Orthop* 204:9-24, 1986.
7. Gravanis MB, Whitesides TE: The unreliability of prognostic criteria in osteosarcoma. *Am J Clin Pathol* 53:15-20, 1970.
8. Hasegawa T, Hirose T, Kudo E, et al: Immunophenotypic heterogeneity in osteosarcoma. *Hum Pathol* 22:583-590, 1991.
9. Iemoto Y, Ushigome S, Fukunaga M, et al: Case report 679. *Skeletal Radiol* 20:379-382, 1991.
10. Jaffe HL (ed): Chondromyxoid Fibroma. *Tumors and Tumorous Conditions of the Bone and Joints*. Philadelphia, Lea & Febiger 203-212, 1958.
11. Jaffe HL (ed): Fibrous Cortical Defect and Nonossifying Fibroma. *Tumors and Tumorous Conditions of the Bone and Joints*. Philadelphia, Lea & Febiger 76-91, 1958.
12. Jaffe HL: Giant Cell Tumor. *Tumors and Tumorous Conditions of the Bone and Joints*. Philadelphia, Lea & Febiger 18-43, 1958.
13. Kurt AM, Unni KK, McLeod RA, Pritchard DJ: Low-grade intraosseous osteosarcoma. *Cancer* 65: 1418-1428, 1990.
14. Matsuno T, Unni KK, McLeod RA, Dahlin DC: Telangiectatic osteogenic sarcoma. *Cancer* 38: 2538-2547, 1976.
15. McKenna RJ, Schwinn CP, Soong KY, Higinbotham NL: Sarcomata of the osteogenic series (osteosarcoma, fibrosarcoma, chondrosarcoma, parosteal osteogenic sarcoma, and sarcomata arising in abnormal bone)—An analysis of 552 cases. *J Bone Joint Surg* 48A:1-26, 1966.
16. Mirra JM: Osseous Tumors of Intramedullary Origin. In Mirra JM, Picci P, Gold RH (eds). *Bone Tumors: Clinical, Radiologic, and Pathologic Correlations*. Philadelphia, Lea & Febiger 326-331, 1989.
17. O'Hara JM, Hutter RVP, Foote FWJ, et al: An analysis of 30 patients surviving longer than 10 years after treatment for osteogenic sarcoma. *J Bone Joint Surg* 50A:335-354, 1968.
18. Price CHG: Osteogenic sarcoma—An analysis of survival and its relationship to histological grading and structure. *J Bone Joint Surg* 43B:300-313, 1961.
19. Sim FH, Kurt AM, McLeod RA, Unni KK: Case report 628. *Skeletal Radiol* 19:457-460, 1990.
20. Sundaram M, Herbold DR, McGuire MH: Case report 370. *Skeletal Radiol* 15:338-342, 1986.
21. Unni KK, Dahlin DC, McLeod RA, Pritchard DJ: Intraosseous well-differentiated osteosarcoma. *Cancer* 40:1337-1347, 1977.
22. Wold LE, Unni KK, Beabout JW, et al: Dedifferentiated parosteal osteosarcoma. *J Bone Joint Surg* 66A:53-59, 1984.
23. Xipell JM, Rush J: Case report 340. *Skeletal Radiol* 14:312-316, 1985.

A review
mal fem
and rec
sis com
to cons
dures.
vival, a
lyzed. I
18 meg
lyzed. I
stability
common
constru
tion in
was 87
with me
80% w
vival a
tions sh
patients
with m
megap

From *B
land Clin
**Depart
of Florid
Reprint
Orthopa
Euclid A
Received
Revised
Accepted